

Medical Quiz

Medical Quiz: Image

Saha DK^a, Saha M^a, Islam R^b

(*Birdem Med J* 2015; 5(2): 119.)

A 75-year-old diabetic, hypertensive male got admitted in BIRDEM ICU with fever and pain during swallowing for 5 days and difficulty in breathing for 2 days. On

examination, he was febrile, tachycardic, tachypnoeic and there was stridor. His blood pressure was 120/60 mm Hg. His X-ray soft tissue neck lateral view is given here.



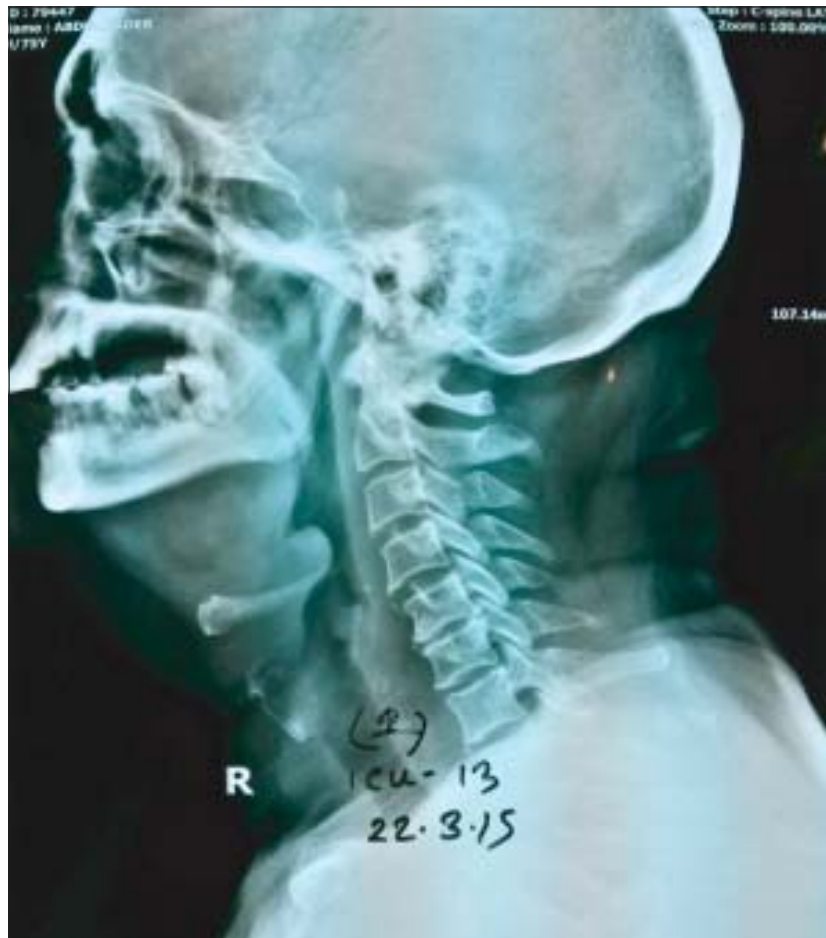

1. What abnormal radiological finding is seen?
2. What is the diagnosis?

a. Dr. Debasish Kumar Saha, Dr. Madhurima Saha, Registrar, Department of Critical Care Medicine, BIRDEM General Hospital

b. Dr. Reezwan Islam, Resident Medical Officer, Department of Critical Care Medicine, BIRDEM General Hospital.

Address of correspondence: Dr. Debasish Kumar Saha, Registrar, Department of Critical Care Medicine, BIRDEM General Hospital.