## **Medical Quiz: Images**

(Birdem Med J 2015; 5(1): 54)

Debasish Kumar Saha

A 62-year old hypertensive male admitted in ICU with altered level of consciousness and right sided weakness for 4 hours. There was no preceding headache, trauma

or convulsion. On examination, he had pulse-90bpm, BP-140/80 mm Hg, GCS-E3, M-4, V-5=12/15 with right hemiplegia. Immediate CT scan of brain and 1 day later MRI brain done are given.

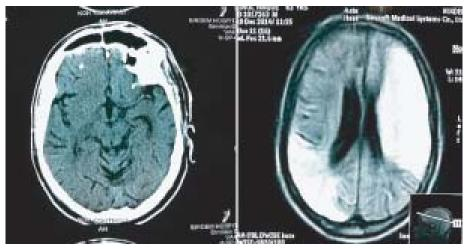

- 1. What is the provisional diagnosis?
- 2. What is the radiological diagnosis of CT Scan of Head?