CASE REPORTS

Melioidosis: Truly Uncommon or Uncommonly Diagnosed in Bangladesh? A CaseReport

RAHIM MA^a, AFROZE SR^b, BARAI L^c, UDDIN KN^b

Abstract

Melioidosis is a rarely reported infectious disease in Bangladesh. Patients may present with fever, soft tissue infection, deep seated abscess, arthritis and septicaemia, specially if immunocompromised. It often mimics tuberculosis. Here we describe a case of melioidosis in a middle aged Bangladeshi diabetic farmer who presented with fever, soft tissue infection and septic arthritis involving right

hip joint. Culture of pus from soft tissue infection and synovial fluid revealed growth of Burkholderia pseudomallei. He was treated with prolonged courses of antibiotics including ceftazidime in initial phase followed by co-trimoxazole and was cured completely.

Key words: Bangladesh, Burkholderia pseudomallei, melioidosis.

(Birdem Med J 2015; 5(Supplement 1): 49-51)

Introduction

Melioidosis (Whitmore disease) is caused by *Burkholderia pseudomallei* (previously known as *Pseudomonas pseudomallei*) infection. Whitmore and Krishnaswami first described it in 1912 in Burma. ¹ It is endemic in South-East Asia and Northern Australia but sporadic cases occur through-out the world. ²Haq JA in 1998 and Jilani MSA et al. in 2010 predicted and forecasted it's possible presence in soil of Bangladesh and finally the source of organism was discovered from soil of Kapasia, Gazipur, Bangladesh in 2013. ³⁻⁵ Though nearly one-third of human population in Bangladesh exhibited sero-positivity against *B. pseudomallei*⁶, previously only a few cases of melioidosis were reported in Bangladesh. ⁷⁻⁹ Here we report a case of melioidosis.

Case Report

A 40-year-old farmer from Kaliakoir, Gazipur, Bangladesh presented with one and half months history of intermittent fever and soft tissue swelling over left upper chest and lower part of neck. He had been experiencing

- Dr. Muhammad Abdur Rahim, FCPS (Medicine), Assistant Professor, Department of Nephrology, BIRDEM General Hospital, Dhaka, Bangladesh.
- Dr. Samira Rahat Afroze, FCPS (Medicine), Registrar, Khwaja Nazim Uddin, FCPS (Medicine), Professor, Department of Internal Medicine, BIRDEM General Hospital, Dhaka, Bangladesh.
- Dr. Lovely Barai, FCPS (Microbiology), Associate Professor, Department of Microbiology, BIRDEM General Hospital, Dhaka, Bangladesh.

Corresponding author: Dr. Muhammad Abdur Rahim, FCPS (Medicine), Assistant Professor, Department of Nephrology, BIRDEM General Hospital, Dhaka, Bangladesh. Email: muradrahim23@yahoo.com

Received: 10 March, 2014, Accepted: 20 April 2015

pain in right hip for 6 days prior to hospitalization. He lost 2 kg weight during this period. He did not have cough, past history of tuberculosis or contact with tuberculosis patient. He denied any history of trauma. He was a known diabetic patient and was on metformin 500 mg once daily for last 4 years without regular follow up. He never travelled outside Bangladesh.

He was anaemic, febrile with a temperature of 101.4°F and haemodynamically stable. He did not have any lymphadenopathy. There was an erythematous, fluctuant swelling in the left upper chest measuring 6 cm x 4 cm with increased local temperature and overlying crusting, and another similar lesion of 2 cm x 2 cm in the lower part of left side of neck with purulent discharge from one point (Fig.-1). He had 2 cm firm, non-tender hepatomegaly. Movement of right hip joint was

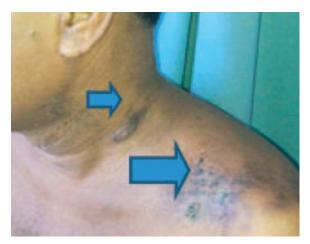

Fig.-1: Soft tissue infection at left upper chest with overlying crusting (wide arrow below) and lower part of neck (small arrow above) with discharge of pus

restricted because of pain. Other physical examination findings were unremarkable.

On admission his haemoglobin was 9.5 gm/dl, normocytic-normochromic, total white cell count was 17,080/cmm with 84% neutrophil and normal platelet count. Erythrocyte sedimentation rate was 102 mm in 1st hour and C-reactive protein was 48 mg/L. Alanine aminotransferase was 140 IU/ml. His diabetes was uncontrolled (random blood glucose 17.2 m.mol/L and HbA1c 10.7%). Chest X-ray postero-anterior view and X-ray pelvis antero-posterior view were normal, but computed tomographic (CT) scan of neck and chest revealed nodules in both lung apices without any cervical lymphadenopathy (Fig-2). Abdominal ultrasonogram (USG) revealed mild hepatosplenomegaly and USG of right hip showed minimal fluid collection within the synovial cavity. Urine routine examination was normal. Urine culture, blood culture and triple antigen all were negative. Culture of pus from discharge of neck lesion revealed growth B. pseudomallei which was resistant to amikacin, aztreonam, colistin, gentamycin, netilmicin and sensitive to augmantin, cefixim, cefotaxim, ceftazidime, ceftriaxone, ciprofloxacin, co-trimoxazole imipenem and tazobactumpiperacillin combinations. USG guided aspiration of right hip joint fluid was purulent and culture showed growth of B. pseudomallei with similar antibiotic sensitivity patterns. So, he was diagnosed as a case of melioidosis.

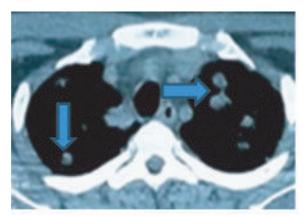

Fig.-2: CT scan of chest showing nodules (arrows) in both lung apices

Initially he was put on split-mixed regimen of insulin, paracetamol and flucloxacilin. After receiving culture reports, his antibiotic was changed to ceftazidime 2 gm

intravenously 8 hourly for 4 weeks. Then he was prescribed co-trimoxazole 960 mg 12 hourly per oral for another 5 months. He was on regular follow up, continued the treatment and cured of disease without any recurrence of symptoms upto 18 months of follow up.

Discussion

Burkholderia pseudomallei is an environmental saprophyte found in soil specially in moist areas, surface water and paddy fields.² Human usually gets infected by inoculation through abraded skin during agricultural works, inhalation and ingestion can also transmit infection. ¹⁰Presentation depends upon human immune status and infective inoculum.² Diabetes mellitus is an important risk factors.^{2,11} Other risk factors include renal failure, renal stone, malignancy, human immunodeficiency virus (HIV) infection, steroid therapy, alcoholism and intravenous drug abuse etc. Melioidosis typically causes abscesses in the lungs, skeletal muscles, visceral organs and rarely in soft tissue.¹² Asymptomatic infections occur and can be reactivated after a long period, even upto 26 years is described.¹³

Since the description of an 8-month old girl, who had pneumonia and septic shock due to melioidosis in 1988, ¹⁴ a few cases of melioidosis have been reported in Bangladeshi population, or among travellers through Bangladesh in some international as well as few local journals. 7-9,15-20 Most of them were diabetic. Their presentations included fever, arthritis, cough, cavitating lung lesion, abscesses in liver, spleen and prostate etc. In recent years, we have encountered five cases of melioidosis among diabetic patients from Tangail, Gazipur, Mymensingh and Chittagong districts of Bangladesh and one returning worker from Brunei having features suggestive of tuberculosis, soft tissue infection, arthritis, liver abscess and lung abscess (unpublished observation). Though no geographic clustering of patients with seropositivity against B. pseudomallei in Bangladesh was described⁶, majority of these cases were from greater Mymensingh area. One reason might be that our hospital primarily deals with diabetic patients, diabetes is a risk factor for melioidosis, and our hospital receives many referral cases from this region of Bangladesh. It is further noted that cases have been described from Feni⁸ and among travellers through Sylhet¹⁶ and Rangpur¹⁸ districts of Bangladesh.

Culture of representative samples specially blood, pus, urine and other body fluids reveals growth of B. pseudomalei and is considered as gold standard. A good liaison between physician and microbiologist is the key in diagnosis of melioidosis, as recognition and identification of B. Pseudomallei depends upon clinical suspicion, and awareness and familiarity of the microbiologist with the cultural characteristics of the organism.² Immunological tests can give rapid results and helps in treatment initiation in severe cases but its utility is limited in endemic areas.^{2,12} Treatment consists of ceftazidime, meropenem, combination of chloramphenicol, doxycycline and trimethoprimsulphamethoxazole (co-trimoxazole). Though ceftazidime is effective in treatment of melioidosis, ceftazidime resistance has been reported in recent years.^{21,22}

So, in conclusion, it can be said that melioidosis is endemic in Bangladesh, though incidence of clinical cases is rare. A high index of suspicion is necessary in appropriate clinical scenario, so that cases can be diagnosed early and treated accordingly, as it is assumed that many such cases are empirically being treated as tuberculosis resulting in poor outcome.

Acknowledgement

We express our acknowledgement to Prof. J. Ashraful Haq, Professor of Microbiology and Principal, Ibrahim Medical College for his valuable advice in preparation of this manuscript.

References

- Whitmore A, Krishnaswami CS. An account of the discovery of a hitherto undiscovered infective disease occurring among the population of Rangoon. Indian Med Gaz 1912;47:262-67.
- Puthucheary SD. Melioidosis in Malaysia. Med J Malaysia 2009;64(4):266-74.
- Haq JA. Melioidosis in Bangladesh To See or Not To See! [Editorial]. Bang J Path 1998;13(1):1-2.
- 4. Jilani MSA, Haq JA. Melioidosis yet to be explored [Editorial]. Ibrahim Med Coll J 2010; 4(1):i-ii.
- Anonymous. Melioidosis: Deadly bacteria in Gazipur soil of Bangladesh. Bangladesh Med J 2013;42(3):99.
- 6. Maude RR, Maude RJ, Ghose A, Amin MR, Islam MB, Ali M et al. Seroepidemiological surveillance of *Burkholderia pseudomallei* in Bangladesh. Trans R Soc Trop Med Hyg 2012;106(9):576-78.

- Uddin KN, Hossain M, Mansur A, Hoque MJA, Khan AR. Melioidosis – A Case Report. J Bangladesh Coll Phys Surg 2001;19:71-74.
- Majumder MI, Haque MM, Ahmed MW, Alam MN, Rahman MW, Akter F et al. Melioidosis in an adult male. Mymensingh Med J 2013;22(2):413-16.
- Barai L, Jilani MSA, Haq JA. Melioidosis Case Reports and Review of Cases Reported Among Bangladeshi Population from 1988-2014. Ibrahim Med Coll J 2014;8(1):25-31.
- Leedarasamee A, Bovornkitti S. Melioidosis: review and update. Rev Infect Dis 1989;11:413-25.
- Suputtamongkol Y, Hall AJ, Dance DAB, Chaowagul W, Rajchanuvong A, Smith MD et al. The epidemiology of melioidosis in Ubon Rathcathani, North-East Thailand. Int J Epidemiol 1994;23:1082-90.
- 12. White NJ. Melioidosis. Lancet 2003;361(9370):1715-22.
- Mays EE, Ricketts EA. Melioidosis: recrudescence associated with bronchogenic carcinoma twenty-six years following geographic exposure. Chest 1975;68:261-63.
- Struelens MJ, Mondol G, Bennish M, Dance DAB. Melioidosis in Bangladesh: a case report. Trans R Soc Trop Med Hyg 1988;82:777-78.
- Kibbler CC, Roberts CM, Ridgway GL, Spiro SG. Melioidosis in a patient from Bangladesh. Postgrad Med J 1991;76:764-66
- Hoque SN, Minassian M, Clipstone S, Lioyd-Owen SJ, Sheridan E, Lessing MPA. Melioidosis presenting as septic arthritis in Bengali men in East London. Rheumatology 1999;38(10):1029-31.
- Minassian MA, Gage A, Price E, Sefton AM. Imipenem for the treatment of melioidosis. Int J Antimicrob Agents 1999;12:263-65.
- Ezzedine K, Malvy D, Steels E, DeDobbeeler G, Struelens M, Jacobs F et al. Imported melioidosis with an isolated cutaneous presentation in a 90-year-old traveler from Bangladesh. Bull Soc Pathol Exot 2007;100(1):22-25.
- Christiani A, King E. Neck mass in a returning traveler. JAMA 2012;309(20):2142-43.
- Al-Shati MH, Joshi RM. A 42-year-old farmer from Bangladesh with respiratory failure, septic arthritis and multiple cavitating consolidations. Chest 2014;146(2):e56-e59.
- White NJ, Dance DA, Chaowagul W, Wattanagoon Y, Wuthiekanun V, Pitakwachara N. Halving of mortality of severe melioidosis by ceftazidime. Lancet 1989; 23: 2(8665):697-701.
- 22. Behera B, Babu TLP, Kamalesh A, Reddy G. Ceftazidime resistance in *Burkholderia pseudomallei:* first report from India. Asian Pac J Trop Med 2012;5(4):329-30.