# Intussuscepted Sigmoid Colonic Lipoma Mimicking Carcinoma Rectum

ROY S<sup>a</sup>, MONDAL SK<sup>b</sup>, MAITRA TK<sup>b</sup>

## Abstract

Adult colorectal intussusception is a relatively rare condition. It is different from that of a child in that, most cases have an organic etiology like a malignant or benign neoplasm. This is a 40 year female patient presenting with passage of blood and mucous per rectum later diagnosed as sigmoidorectal intussusception due to submucous lipoma in sigmoid colon

# Introduction

Intussusception may be described as telescoping of a segment of bowel into its adjacent one. It is a relatively uncommon cause of intestinal obstruction in adult (less than 1%).<sup>1</sup> Of all intussusception cases only 6%<sup>2</sup> occur in adult and most of them are in the right colon. Unlike pediatric cases 80%<sup>3</sup> of adult intussusception has a pathologic lead point. Adenomatous polyp, adenocarcinoma, lymphoma, leomyosarcoma, and rarely lipoma are responsible<sup>4,5</sup> in colocolic intussusception. Colonic lipoma as a lead point of intussusception is uncommon, and twice as frequent in women than in men.<sup>6</sup> We present a female patient with a large lipoma in sigmoid colon causing colorectal intussusception and growth protruding through rectum.

#### **Case Report**

A lady of 40 years presented with passage of blood and mucous per rectum for 7 days, and sense of incomplete bowel evacuation for 3 months. When she presented to us, on inspection of perianal region, anus was patulous with blood and mucus soiling in the perianal region. Bloody discharge was so much that she had to wear a sanitary napkin.

Received: 27 April, 2014 Accepted: 20 April 2015

that was protruding through anus giving the appearance of a large polypoid rectal growth.

Key words: Carsinoma rectum, Colonic lipoma, Intussusaption.

(Birdem Med J 2015; 5(Supplement 1): 56-58)

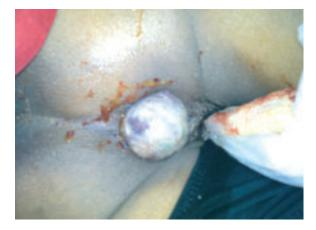

Fig.-1: Large growth protruding through rectum.

Digital rectal examination revealed a large pedunculated mass in the rectum. Its upper limit could not be reached. She was immediately sent for a per-rectal biopsy and was advised to report with the histopathology report on OPD in 3 days.

But on that night the mass bulged out through the anus and patient was unable to bear the pain so she got admitted from the surgical emergency. Manual reposition of the lump was done. Patient was given inj. pathedine for pain and local magnesium sulphate ( $Mgso_4$ ) compression was given to reduce the perianal edema.

She was mildly anaemic and anxious but otherwise normal. Her vitals were stable. Her abdomen was not distended, slightly tender on palpation. There was no palpable lump in the abdomen. Bowel sound was sluggish. Other systemic examination showed no

a. Dr. Sharmistha Roy, Assistant Professor of Surgery, BIRDEM General Hospital.

b. Dr. Samiron Kumar Mondal, Dr. Tapash Kumar Maitra, Associate Professor of Surgery, BIRDEM General Hospital
Address of Correspondence: Dr. Sharmistha Roy, Assistant
Professor of Surgery, BIRDEM General Hospital, E-mail: sprmista@yahoo.com

abnormality. So, our provisional diagnosis was prolapsed rectal growth, probably malignant.

Histopathology report from per rectal punch biopsy taken previously showed - *coagulative necrosis of tissue, few entrapped polymorphs and lymphocytes are seen. No viable rectal mucosal tissue is seen. Repeat biopsy is recommended.* 

Colonoscopy and biopsy was adviced to exclude any synchronous growth proximally. Colonoscopy report revealed: distorted rectum and colonoscope could not be passed beyond the prolapsed growth. Ultrasonogram of whole abdomen reveled: *gross thickening of wall of sigmoid colon and rectum*. Serum CEA level reveled: 2.8 ng/ml. (not raised). Haematological and biochemical parameter were within normal limit. CXR- NAD. ECG-within normal limit, echocardiogram-LVEF-64%. No wall motion abnormality.

We had to proceed with a working diagnosis of *growth in the rectum (probably malignant)*. We arranged surgery on 24 June 2013 with the plan of anterior resection (APR). Patient and her husband were counseled accordingly.

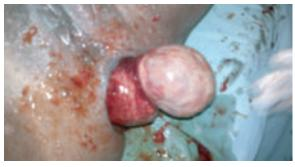

**Fig.- 2:** Intussuscepted simoid colon bulging through anus after muscle relaxation under GA.

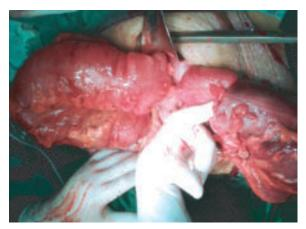

**Fig.-3:** Invagination of finger through intussusceptum & intussuscepien in an attempt to reduce intussusception.

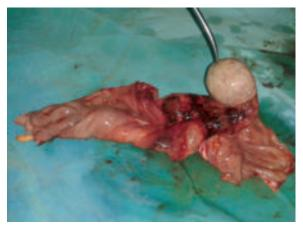

**Fig.-4:** Resected portion of sigmoid colon with pedunculatedlipomatous polyp.

#### **Operation** Note

Abdomen was opened by lower midline incision. The whole descending colon and transverse colon was loaded with hard stool. There was a colorectal intussusception and sigmoid colon was pushed along with a large polypoid growth in it through rectum and anal canal, appearing as a prolapsed rectal growth. Then we attempted to reduce the intussusception by simultaneous gentle pushing of the sigmoid intussuscipiens with the polyp per-rectally and invagination of the the index finger between the intussusceptum and intussuscipiens per abdomonaly with gentle milking. At one stage intussusception couldn't be reduced further as the portion of the sigmoid colon was edematous, inflamed and fragile. So, we did the Hartman's procedure and specimen was sent for histopathology.

## *Histopathology*

Sub mucous polypoid lipoma arising from colonic wall. Overlying mucosa is necrotic. Wall of resected portion of colon is congested. No granuloma or malignancy seen.

Her post operative period was uneventful. Colostomy started working in 2 days. We discharged her on 10<sup>th</sup> POD with the advice of readmission after 6 weeks for Hartman reversal. After 6 weeks restoration of bowel continuity was done and she is now doing fine in 6 months follow up.

# Discussion

Colonic lipoma are rare with a reported autopsy incidence of 0.2%.<sup>7</sup> They are commonly located at the right colon(90%) in particular the caecum.<sup>8</sup> Majority occurs in elderly and usually does not produce symptoms unless they exceed 20mm in diameter.<sup>9</sup> Colonic ipomas can be sub-mucous, intramural, or sub serosal. In our case it was a giant submucous pedunculated lipomamea suring about 5cm x 5cm x 5cm.

Sub mucous pedunculated lipomas can produce symptoms like per rectal bleeding, abdominal pain and vomiting due to intestinal obstruction and intussusception.<sup>10</sup>

Preoperative diagnosis of adult intussusception can be done with a high level of clinical suspicion, presence of a sausage shaped mass per abdominaly in some cases. USG can rarely diagnose a lipoma in the colon causing intussusception. CT Scan shows typical features of donut/bulls eye/ target sign<sup>1</sup> on cross section of intussuscepted portion of gut if carefully looked for. Barium studies can demonstrate classic "coil spring" sign at the point of intussusception.<sup>1</sup> Colonoscopy on the other hand has been reported to be useful for both diagsosis and treatment of such cases in the form of reduction of intussusception and snaring of the polyp. But there is a significant risk of perforation, and in all cases consent of laparotomy should be taken prior to procedure.

Inspite of all investigations many cases are dignosed at laparotomy because they present as an emergency in the form of intestinal obstruction. Most reported cases of sigmoido-recto-anal intussusception in the literature are caused by adenoma or carcinoma.<sup>11</sup> In our case it was a giant submucous lipoma. But unfortunately though the growth was very reachable, a pre-operative histopathological diagnosis could not be made because the mucosa over the growth was necrosed. So, we had to keep malignant growth in our provisional diagnosis and plan our surgery accordingly. In our case the lowest intussuscepted segment was located in the lower rectum without protrusion through the anus initially. Later it did protrude through anus, and laparotomy was done after patient councelling.

Pedunculated lipoma in left colon is a rare entity. So far 254<sup>12</sup> cases reported in literature. Incidence of

submucous colonic lipoma is approximately 0.26%,<sup>13</sup> which is again very rare. Preoperative differentiation between benign and malignant growth will be helpful to limit the extent of surgery, and avoid hemicolectomy or permanent colostomy.

## References

- 1. Triantopoulou C, Vassilaki A, Filippou D. Abdom imaging 2004; 29: 426-28.
- Gayer G, Apter S, Hofmann C, Nass S, Amitai M, Zissin R, et al. Intussusception in adults: CT diagnosis. *ClinRadiol* 1998; 53: 53-57
- Stubenbord WT, Thorbjarnarson B. Intussusception in Adults. Ann Surg 1970; 172: 306-10.
- Taylor BA, Wolff BG. Colonic Lipomas, report of 2 unusual cases andreview of Mayo Clinic experience, 1976-1985. Dis Colon Rectum 1987; 30: 888-93.
- Rogers SO, Stanely LM. A giant colonic lipoma as lead point for intermittent colocolic intussusception. Surgery 2002; 131: 678.
- Crozier, F. Portier, F. Wilshire. CT scan diagnosis of colocolicintussusception due to lipoma in left colon.Annales de Chirugie 2002; 127: 59-61.
- HO KJ, Shin MS, Tishler JM. Computed tomographic distinction of submucosallipoma and adenomatous polyp of colon. Gastrointest Radiol 1984; 9(1): 77-80.
- Chan KC, Lin NH, Lien HC, Chan SL, Yu SC. Intermittent intussusception caused by colonic limpoma. J Formos Med Assoc 1998; 97:63-65.
- Nagorney DM, Sarr MG, Mcllrath DC. Surgical management of intussusception in adult. Ann Surg 1981;193:230-36.
- Kabaalioglu A, Gelen T, Aktan S, Kesici A, Bircan O, Lüleci E. Acute colonic obstruction caused by intussusception and extrusion of a sigmoid lipoma through the anus after barium enema. Abdom Imaging 1997;22:389–91.
- Park KJ, Choi HJ, Sung H. Sigmoidorectal intussusception of the adenoma of sigmoid colon treated by laparoscopic anterion resection after sponge on stick assisted manual reduction. World J Gastroenterol 2006; 12(1): 146-49.
- Hayes HT, Burr HB, Melton WT. Submucous lipoma of the colon.Review of the literature and report of four cases. Dis Colon Rectum 1960;3:145–48.
- Notaro JR, Masser PA. Annular colon lipoma; a case report and review of the literature. Surgery 1991; 110:570–72.