

Medical Quiz

Medical Quiz: Images

Samad T^a, Rahim MA^b, Saha SK^c, Haque WMM^d

(*BIRDEM Med J* 2017; 7(2): 172)

A young lady presented with rash over lower limbs (Image A) and buttock (Image B) for 3 days.



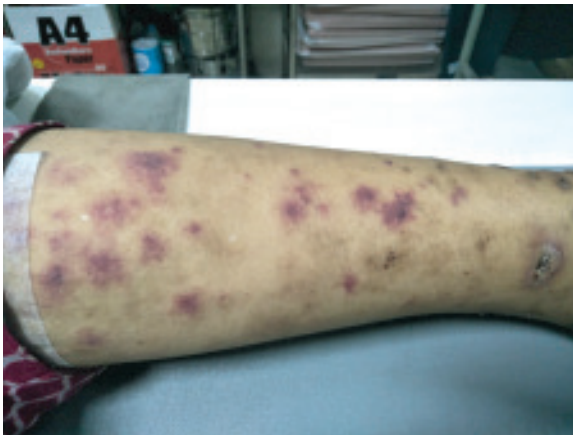

Image A. *Rash over lower limb*



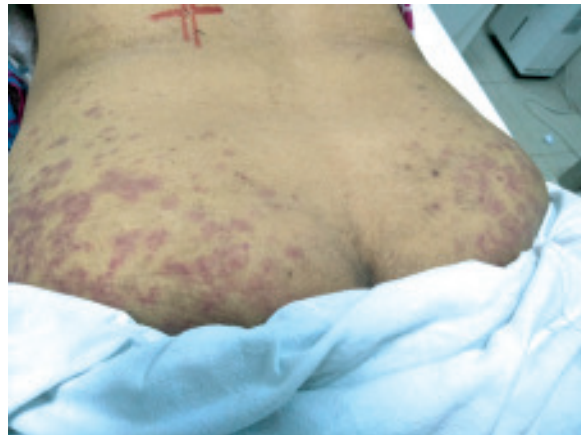

Image B. *Rash over buttock*

- Q1. What is your clinical diagnoses?
- Q2. What clinical clues one should look for.
- Q3. What two investigations has done to this patient and what is your expected findings?
- Q4. What is the prognosis of this disease?
- Q5. What are the poor prognostic factors?

Author Information

- a. Dr. Tabassum Samad, Assistant Professor, Nephrology
- b. Dr. Muhammad Abdur Rahim, Assistant Professor, Nephrology
- c. Dr. Shudhanshu Kumar Saha, Registrar, Nephrology
- d. Dr. Wasim Md Mohosin Ul Haque, Associate Professor, Nephrology

Received: November 25, 2016

Accepted: February 28, 2017