

Hand, Foot and Mouth Disease (HFMD): An Update

PROBIR KUMAR SARKAR¹, NITAL KUMAR SARKER², MD. ABU TAYAB³

Abstract

Hand, foot, and mouth disease (HFMD) also known as vesicular stomatitis with exanthema, first reported in New Zealand in 1957 is caused by Coxsackie virus A16 (CVA16), human enterovirus 71 (HEV71) and occasionally by other HEV-A serotypes, such as Coxsackie virus A6 and Coxsackie virus A10, are also associated with HFMD and herpangina. While all these viruses can cause mild disease in children, EV71 has been associated with neurological disease and mortality in large outbreaks in the Asia Pacific region over the last decade. It is highly contagious and is spread through direct contact with the mucus, saliva, or feces of an infected person. This is characterized by erythematous papulo vesicular eruptions over hand, feet, perioral area, knee, buttocks and also intra-orally mostly in children, typically occurs in small epidemics usually during the summer and autumn months. HFMD symptoms are usually mild and resolve on their own in 7 to 10 days. Treatment is symptomatic but good hygiene during and after infection is very important in preventing the spread of the disease. Though only small scale outbreaks have been reported from United States, Europe, Australia Japan and Brazil for the first few decade, since 1997 the disease has conspicuously changed its behavior as noted in different Southeast Asian countries. There was sharp rise in incidence, severity, complications and even fatal outcomes that were almost unseen before that period. There are reports of disease activity in different corners of India since 2004, and the largest outbreak of HFMD occurred in eastern part of India in and around Kolkata in 2007 and Bhubaneswar, Odisha in 2009. In recent years there are cases of HFMD have been seen in Bangladesh also. Although of milder degree, continuous progress to affect larger parts of the neighboring may indicate vulnerability of Bangladesh from possible future outbreaks.

Key Words: Hand, foot, and mouth disease.

Introduction

Hand, foot and mouth disease, or HFMD, one of the most distinctive rash syndromes, first reported in New Zealand in 1957 is a contagious illness caused by different viruses. Infants and children younger than 5 years are more likely to get this disease. Older children and adults can also get it.¹

It is characterized by a brief febrile illness in children and typical skin rash, with or without mouth ulcers. Typically, the rash is papulovesicular and affects the palms or soles of the feet, or both. In some cases the rash may be maculopapular without vesicles, and may also involve the buttocks, knees or elbows, particularly

in younger children and infants.² Herpangina or HA is also characterized by fever and multiple, painful mouth ulcers, predominantly affecting the posterior oral cavity, including the anterior pharyngeal folds, uvula, tonsils and soft palate. In some children, the mouth ulcers can affect other parts of the mouth, including the buccal mucosa and tongue, with relative sparing of the posterior aspect of the oral cavity.²

In practice it is not uncommon for children to complain first of painful oral ulcers before typical skin lesions appear over the palms and soles a day or two later. From a clinical perspective, HFMD and HA could be considered to represent both ends of a spectrum of mucocutaneous manifestations in a childhood febrile rash syndrome, where herpangina with isolated oral mucosal involvement is at one end, and HFMD with a combination of oral lesions and skin changes affecting palms and soles at the other.¹⁻³

1. Resident Physician (Assistant Professor), Dhaka Shishu (Children) Hospital.

2. Assistant Professor, Dhaka Shishu (Children) Hospital.

3. Assistant Professor, Dhaka Shishu (Children) Hospital.

Correspondence: Dr. Probir Kumar Sarkar, Resident Physician (Assistant Professor), Dhaka Shishu (Children) Hospital, Dhaka, Email: tultulprobir@yahoo.com

Etiology

The major etiological agents that cause HFMD are the human enteroviruses species A (HEV-A), particularly coxsackievirus A16 (CA16) and enterovirus 71 (EV71). These belong to the genus Enterovirus. Other HEV-A serotypes, such as Coxsackievirus A6 and Coxsackievirus A10, are also associated with HFMD and herpangina. While all these viruses can cause mild disease in children, EV71 has been associated with neurological disease and mortality in large outbreaks in the Asia Pacific region over the last decade.^{4,5} Enteroviruses are non-enveloped, small RNA, single-stranded, positive-sense viruses in the picornaviridae family. The genus Enterovirus contains a large number of agents that produce a broad range of illnesses and the genus name reflects the importance of the gastrointestinal tract as the primary site of invasion, replication and the source of transmission.⁶

Epidemiology

Enterovirus infections are common and have a worldwide distribution. Many small and large outbreaks associated with EV71 infection have been reported throughout the world since the early 1970s. Disease associated with EV71 infection was first described by Schmidt and colleagues in 1974, who reported on 20 patients with CNS disease, including one fatality in California, United States of America, between 1969 and 1972.⁷ In temperate climates there are annual epidemic peaks in spring, summer and fall, although some transmission occurs year-round. Enteroviruses are responsible for 33-65% of acute febrile illnesses and 55-65% of hospitalizations for suspected sepsis in infants during the summer and fall in the USA, and 25% year round. In tropical and semitropical areas, enteroviruses circulate year round.⁸

Humans are the only known reservoir for human enteroviruses. Virus is primarily spread person to person, by the fecal, oral and respiratory routes, and vertically from mother to neonate. Enteroviruses can survive on environmental surfaces, permitting transmission via fomites and also can frequently be isolated from water sources and sewage and can survive for months in wet soil. Transmission occurs within families, daycare centers, schools, playgrounds, summer camps, orphanages, and hospital nurses. If a member of a household is infected, there is $\geq 50\%$ risk of spread to nonimmune household contacts.^{1, 8}

The incubation period is typically 3-6 days, except for a 1-3 day incubation period for acute hemorrhagic conjunctivitis. Infected children both symptomatic and asymptomatic, frequently shed cultivable enteroviruses from the respiratory tract for < 1-3 week, whereas fecal shedding continues up to 7-11 weeks.⁸

Large outbreaks of enterovirus infections have included epidemics of echovirus meningitis in numerous countries, epidemics of hand-foot-and-mouth disease with severe central nervous system (CNS) and/or cardiopulmonary disease in young children due to enterovirus 71 in Asia and Australia and outbreaks of acute hemorrhagic conjunctivitis due to enterovirus 70, coxsackievirus A24, and coxsackievirus A24 variant in tropical and temperate regions. China reported yearly outbreaks from January to July since 2009. The number of cases reported was 115,000 cases in 2009, 70,756 in 2010, 1,654,866 in 2010, 1,340,259 in 2011 and 1,520,274 cases in 2012. There were 50 deaths in 2009, 537 in 2010, 437 in 2011 and 431 deaths were reported in 2012.^{9,10}

Clinical Features

Hand, foot and mouth disease is usually a mild illness, with or without low-grade fever. The oropharynx becomes inflamed and contains scattered vesicles on the tongue, buccal mucosa, posterior pharynx, palate, gingival, and/or lips. These may ulcerate, leaving 4 to 8 mm shallow lesions with surrounding erythema. Maculopapular, vesicular and/or pustular lesions may occur on the hands and fingers, feet and buttocks and groin. The hands are more commonly involved than the feet, usually mildly tender and occur more commonly on the dorsal surfaces but frequently also on palms and soles and resolve in about one week. HFMD caused by enterovirus 71 is frequently more severe than coxsackievirus A16 disease, with high rates of neurologic and cardiopulmonary involvement, including brainstem encephalomyelitis, neurogenic pulmonary edema, pulmonary hemorrhage, shock and rapid death, especially in young children.^{1,8}

Herpangina is characterized by sudden onset of fever, sore throat, dysphagia, and lesions in the posterior pharynx. Blisters and sores in the mouth can make eating and swallowing painful, so children may not want to eat or drink. Headache and backache may occur in older children, and vomiting and abdominal pain occur in 25% cases. Characteristic lesions, present on the anterior tonsillar pillars, soft palate, uvula, tonsils, posterior pharyngeal wall, and

occasionally, the posterior buccal surfaces, are discrete 1-2 mm vesicles and ulcers that enlarge over 2 to 3 days to 3-4 mm and are surrounded by erythematous rings that vary in size up to 10 mm. Most cases are mild, fever generally lasts 1-4 days and resolution of symptoms occurs in 3-7 days.^{1, 8}

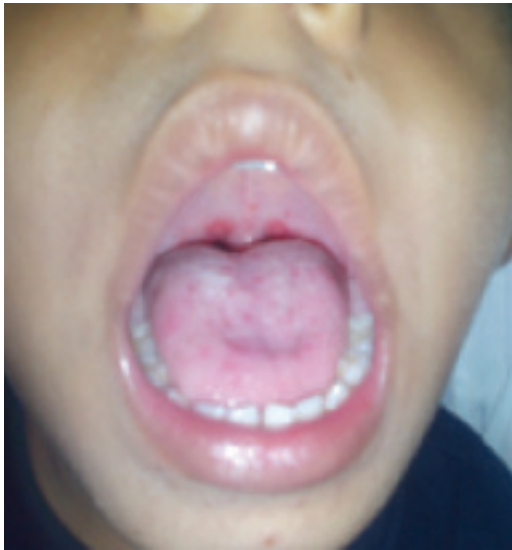

Fig.-1: *Herpangina*



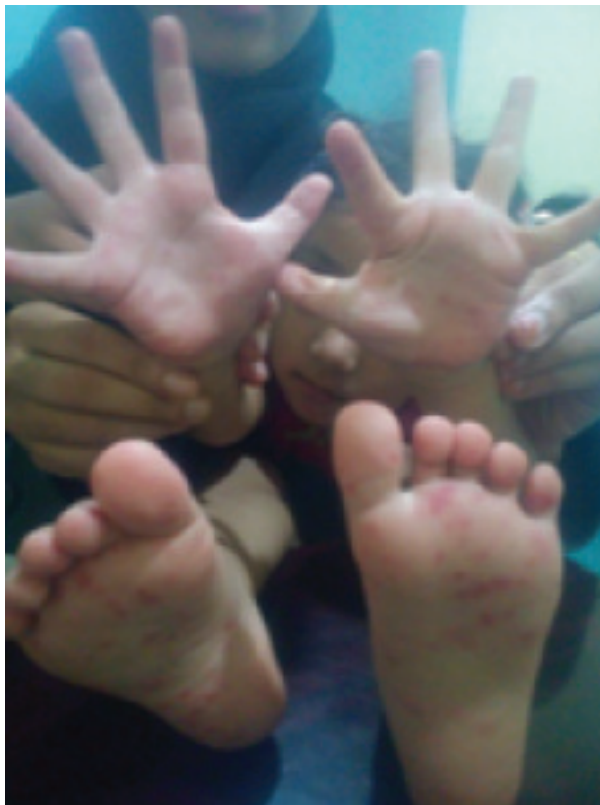

Fig.-2: *Rash on palms and soles*

Differential Diagnosis

The differential diagnoses for HFMD include herpetic gingivostomatitis, aphthous stomatitis, scabies infestation, chickenpox (varicella), measles and rubella. In herpetic gingivostomatitis, patients are usually febrile and look toxic. They may have gingival erythema, swelling or bleeding, and associated cervical lymphadenopathy. There may be circumoral ulcers or vesicles without extremity involvement. Aphthous stomatitis is characterized by larger, ulcerative lesions of the lips, tongue and buccal mucosa that are exquisitely painful. It most commonly affects older children and adults, can have multiple recurrences, and is generally not associated with constitutional symptoms. Scabies infestation may sometimes be confused with HFMD because it also causes pustules, vesicles or nodular lesions over the hands and feet. An intense itch and interdigital space involvement are useful clinical clues to parasitic infestation. In contrast to HFMD, varicellar lesions are centrifugal in distribution and involve a larger skin area, including the scalp, but spare the palms and soles. The varicellar lesions heal by formation of crusts, while vesicles of HFMD resolve by reabsorption of vesicular fluid. Besides generalized maculopapular rash, children with a typical measles infection often present with cough, coryza and conjunctivitis, and Koplik spots may be found on examination of the mouth. The skin rash in rubella has centripetal distribution and occipital lymphadenopathy.¹

Diagnosis

Diagnosis is usually clinical and based on the patient's age, symptoms, and type and location of rash or sores. Generally, a doctor does not need a test to diagnose HFMD. Sometimes, he or she may take a throat swab or collect a sample of blister fluid or stool to test what kind of enterovirus is causing illness.

Treatment

Medications are usually not needed as HFMD is a viral disease that typically gets better on its own. Currently, there is no specific treatment for hand, foot and mouth disease. However, some things can be done to relieve symptoms, such as

- Taking over-the-counter medications to relieve pain and fever (Caution: Aspirin should not be given to children).
- Using mouthwashes or sprays that numb mouth pain.

- If the baby cannot swallow and becomes dehydrated, intravenous fluid may be needed.

Mild HFMD cases only need symptomatic treatment. Treatment of fever and relief of symptoms,

adequate hydration and rest are important. Parents and care takers should be educated on hygiene and measures that they should take to prevent transmission to other children.^{1, 8}

Complications

Complications from the viral infections that cause HFMD are rare, but require immediate medical treatment if present. HFMD infections caused by Enterovirus 71 tend to be more severe and are more likely to have neurologic or cardiac complications including death than infections caused by Coxsackievirus A16.¹¹ Viral or aseptic meningitis can occur with HFMD in rare cases and is characterized by fever, headache, stiff neck, or back pain. The condition is usually mild and clears without treatment—however, hospitalization for a short time may be needed. Other serious complications of HFMD include encephalitis (swelling of the brain), or flaccid paralysis in rare circumstances.^{11,12} Fingernail and toenail loss have been reported in children 4-8 weeks after having HFMD. The relationship between HFMD and the reported nail loss is unclear however, it is temporary and nail growth resumes without treatment.¹³

Prevention

There is no vaccine to protect against the viruses that cause hand, foot, and mouth disease.

A person can lower their risk of being infected by

- Washing hands often with soap and water, especially after changing diapers and using the toilet. Cleaning and disinfecting frequently touched surfaces and soiled items, including toys.
- Avoiding close contact such as kissing, hugging, or sharing eating utensils or cups with people with hand, foot, and mouth disease.

If the outbreak occurs in primary schools

- Principals, teachers and supervisors shall be alerted to look out for children with fever, rash / blisters on palms and soles and to isolate them immediately. Screening before coming to class is recommended.

- Ensure that the infected children remain away from the institution for at least ten days after onset of symptoms and must be certified free from infection by a registered medical practitioner prior to returning to school.
- Health education to the students on the disease, mode of transmission, importance of good personal hygiene.
- If closure is necessary, just closed the affected class. Closure of the whole school is unnecessary as HFMD in older children is usually very mild and so far no complication has been documented from this age group.

Hand, Foot and Mouth Disease: Bangladesh Perspective

The first major outbreak of HFMD occurred in Sarawak, Malaysia in 1997 in the Asia Pacific region.¹⁴ Though there are reports of disease activity in different corners of India since 2004, the largest outbreak of HFMD occurred in eastern part of India in 2007, where about 38 cases of HFMD in and around Kolkata was reported.¹⁵ Seventy eight cases of HFMD mostly children from 5-14 years were detected between September 7 and November 6, 2009 in Bhubaneswar, Odisha.¹⁶ Although of milder degree, continuous progress to affect larger parts of the neighboring may indicate vulnerability of Bangladesh from possible future outbreaks. Though there is no national data on HFMD in Bangladesh, potential human infecting enterovirus strains are present in non-human primates and an enterovirus outbreak of conjunctivitis where about 70 cases was reported in 1981.^{17,18}

Conclusion

In contrast to poliomyelitis, another enteroviral disease renowned for its significant neurological complications, HFMD has been considered to be a benign disease of self limiting nature. For this reason this has got less attention from the medical fraternity, researchers, public health department and policy makers. Following the near complete eradication of poliovirus, HEV71, the non-polio enterovirus may become the greatest threat to cause significant neurological complications. This is evident from the non-availability of effective vaccines or stringent preventive policy. There is insufficient level of awareness among the practitioners. Now with many fatal attacks in different Southeast Asian countries, it has become a cause of concern.

References

1. Robinson CR, Doane FW, Rhodes AJ. Report of an outbreak of febrile illness with pharyngeal lesions and exanthema: Toronto, summer 1957; isolation of group A Coxsackie virus. *Can Med Assoc J.* 1958; 79: 615-21.
2. Ooi MH. Clinical features, diagnosis and management of human enterovirus 71 infection. *Lancet Neurology.* 2010; 9:1097-1105.
3. World Health Organization. Enterovirus type 71 surveillance, 1979.
4. McMinn P. Phylogenetic analysis of enterovirus 71 strains isolated during linked epidemics in Malaysia, Singapore, and Western Australia. *Journal of Virology.* 2001;75:7732-38.
5. Bible JM. Genetic evolution of enterovirus 71: epidemiological and pathological implications. *Reviews in Medical Virology.* 2007;17:371-79.
6. Oberste MS. Improved molecular identification of enteroviruses by RT-PCR and amplicon sequencing. *Journal of Clinical Virology.* 2003; 26:375-77.
7. Schmidt NJ, Lennette EH, Ho HH. An apparently new enterovirus isolated from patients with disease of the central nervous system. *Journal of Infectious Diseases.* 1974;129:304-09.
8. Kliegman RM, Stanton BF, St. Geme JW, Schor NF, Behrman RE. *Nelson Textbook of Pediatrics.* 19th ed. Elsevier; 2013. p. 1088-1092.
9. Emerging disease surveillance and response. Hand, Foot and Mouth Disease. World Health Organization 2013. Retrieved 16 October 2013.
10. Hand, foot and mouth disease. https://en.wikipedia.org/wiki/hand,_foot_and_mouth_disease
11. Sharma N. Hand, foot and mouth disease: current scenario and Indian perspective. *Indian Journal of Dermatology, Venereology and Leprology.* 2013;79: 165-75.
12. Huang CC, Liu CC, Chang YC, Chen CY, Wang ST. Neurologic complications in children with enterovirus 71 infection. *The New England Journal of Medicine.* 1999;341: 936-42.
13. Hand, Foot and Mouth Disease. Complications. Centers for Disease Control and Prevention. 2011. Retrieved 18 October 2013.
14. Podin Y, Gias EL, Ong F, Leong YW, Yee SF, Yusof MA, et al. Sentinel surveillance for human enterovirus 71 in Sarwak, Malaysia: Lessons from the first 7 years. *BMC Public Health.* 2006; 6:180.
15. Sarma N, Sarkar A, Mukherjee A, Ghosh A, Dhar S, Malakar R. Epidemic of hand, foot and mouth disease in West Bengal, India in August 2007: A multicentric study. *Indian J dermatol.* 2009;54: 26-30.
16. Bikash R K, Bhagirathi D, Shantanu K K. An outbreak of Hand, Foot and Mouth Disease in Bhubaneswar, Odisha. *Indian Pediatr.* 2013; 50: 139-42.
17. An outbreak of Enterovirus conjunctivitis in Bangladesh. *Trans R. Soc Trop Med Hyg.* 1983;77:217-218.
18. www.gideononline.com accessed on 11 February 2015.