## **IMAGES IN CLINICAL MEDICINE**

## WALDMANNS DISEASE : ENDOSCOPIC FINDING Ahmedul Kabir<sup>1</sup>

Received: 03 December 2015

Accepted: 09 June 2016

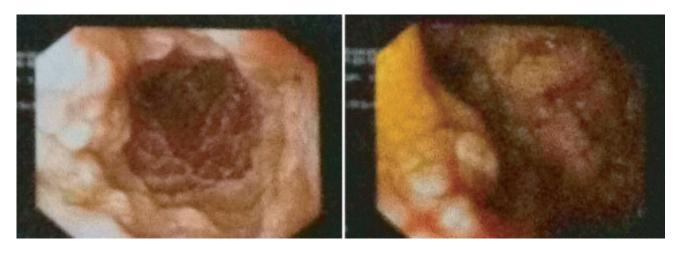

A 16 yrs old man presented with swelling of whole body and passage of loose stool for 1 year and blurring of vision for 6 months. There was no history of No history of epigastric pain, jaundice, itching, heamatemesis, malaena. No history of fever, cough, night sweats, breathlessness, tuberculosis or contact with known case of smear positive pulmonary Tb. Examination revealed generalized edema, koilonychia, brittle nail and papilledema .

Upper GIT endoscopy revealed multiple whitish nodule with some mucosal elevations, on the background of whitish mucosa which is consistent with Waldmanns disease (primary Intestinal Lymphangactesia)<sup>1,2</sup>. Picture like Primary Intestinal Lymphangiectasia were suggested in the endoscopy report<sup>2,3</sup>. Macroscopic abnormalities are usually obvious with creamy yellow of jejunal villi corresponding to marked dilation of the lymphatics within the intestinal mucosa. Duodenal biopsy revealed edematous lamina propria intraepithelial lymphocytes are mildly increased (15-20/100 enterocyte). The lamina propria also reveals congestion and increased number of chronic inflammatory cell including lymphocyte.<sup>3</sup>

## References

- Waldmann TA, Steinfeld JL, Dutcher TF, Davidson JD, Gordon RS: The role of the gastrointestinal system in "idiopathic hypoproteinemia". Gastroenterology. 1961, 41: 197-207.
- P. Chamouard, H. Nehme-Schuster, J.-M. Simler, G. Finck, R. Baumann, J.-L. Pasquali. Videocapsule endoscopy is useful for the diagnosis of intestinal lymphangiectasia.Digestive and liver disease, September 2006. Volume 38, Issue 9: 699–703
- Aoyagi K , Iida M , Yao T , Matsui T , Okada M , Oh K, Fujishima M, Characteristic endoscopic features of intestinal lymphangiectasia: correlation with histological findings. Hepato-gastroenterology. 1997; 44(13):133-138

<sup>1.</sup> Associate Professor of Medicine, Dhaka Medical College