Bangladesh Journal of Medicine (BJM)

ISSN: 1023 - 1986 eISSN: 2408 - 8366

# CASE REPORT

# INFECTIVE ENDOCARDITIS IN A PATIENT DUE TO ROSEOMONAS GILARDII A TERTIARY CARE HOSPITAL

MOHAMMAD FERDOUS UR RAHAMAN<sup>1</sup>, MD. ABUL KALAM AZAD<sup>2</sup>, MEHEDY AHMED MUNNA<sup>3</sup>

#### Abstract:

Roseomonas gilardiii a species of Gramnegative, strictly aerobic, coccobacilli-shaped, pink-pigmented bacterium pathogenic for humans, causing rare cause of bacteremia and other infections especially who are immunosuppressed . These bacterias are detected after several days growth in culture, and typical pink, mucoid colonies are found. In this case infective endocarditis in a patient due to roseomonas gilardii and the clinical course with isolation of the organism in Bangabandhu Sheikh Mujib Medical University (BSMMU) is reported.

**Key words:** Roseomonas gilardii, *Infective Endocarditis*, coccobacilli, *Pink-pigmented bacterium*.

Received: 2.11.2021

Accepted: 09.11.2021

DOI: https://doi.org/10.3329/bjm.v33i1.56800

**Citation:** Rahaman MFU, Azad MAK, Munna MA. Infective Endocarditis in a Patient due to Roseomonas Gilardii at BSMMU.. Bangladesh J Medicine 2022; 33: 109-113.

### Introduction:

The genus *Roseomonas* is a pink-pigmented, oxidative, mucosal Gram-negative coccobacilli, which is mostly isolated from environmental samples, such as water, soil, air and plants

The genus *Roseomonas*, its type species *Roseomonas* gilardii, and *Roseomonas* cervicalis were described in 1993 in clinical samples though a new group of pinkpigmented non-fermentative bacteria was defined by the Centers for Disease Control and Prevention to indicate these bacteriae about 10 yearsbefore.<sup>1,2</sup>

The environmental source for infection is mainly considered in published data due to the origin of most *Roseomonas* species and to their affiliation to the family *Acetobacteraceae* in *Rhodospirillales*.<sup>3</sup>

Roseomonas gilardii is the most commonly isolated species and is strongly associated with septicemia and underlying illness.<sup>4</sup>

Humans infections have mainly been observed during primary or healthcare-associated infections in patients with comorbidity and/or indwelling devices.<sup>3</sup>

Detection of this bacteria required several days of growth in culture environment, where characteristic pink, mucoid colonies are found. <sup>5</sup>

The clinical specimens where the microorganism was isolated include wounds, exudates, abscesses and genitourinary specimens, blood. Moreover, infection can be associated with peritoneal dialysis and osteomyelitis. The clinical significance of these isolates is a crucial matter in individuals with underlying illness such as cancer and diabetes and in a study that reviewed of 35 cases from which *Roseomonas* strains were isolated, 60% were found to be related with underlying illness. <sup>4</sup>

In our case a patient with long history of high-grade fever that was not responding to several antibiotic

- 1. Associate Professor, Department of Internal Medicine, Bangabandhu Sheikh Mujib Medical University, Shahbag, Dhaka, Bangladesh.
- 2. Professor, Department of Internal Medicine, Bangabandhu Sheikh Mujib Medical University, Shahbag, Dhaka, Bangladesh.
- 3. Junior consultant, Anaesthesiology, Beanibazarupazila health complex, Beanibazar, Sylhet.

**Address of Correspondence:** Dr. Mohammad Ferdous Ur Rahaman, Associate Professor, Department of Internal Medicine, Bangabandhu Sheikh Mujib Medical University, Shahbag, Dhaka, Bangladesh. Mobile: 01711615865. E-mail: ferdousbsmmu@yahoo.com

 $\textbf{\textit{Copyright:}} @ 2021 \ Associations \ of \textit{Physicians of Bangladesh}$ 

who is finally diagnosed as infective endocarditis with *Roseomonasgilardi*üs reported here.

### Case report:

A 52-year-old type 2 diabetic, non-hypertensive,non-smoker, non-alcoholic man residing in laxmipur, Bangladesh presented with fever and weight loss for 6 months. Patient developed fever while he was in Saudi Arabia 6 month back which was high grade, continued associated with chills, rigor and profuse diaphoresis. The highest recorded temperature was  $104^{0}\,\mathrm{F}$ .

He was initially treated in Saudi Arabia by empirical antibiotic but the fever didnot resolve. Then he came back to Bangladesh and received treatment from local physician with inj.Meropenem; yet there was no improvement. After that, he got admitted in a private hospital three months ago and was diagnosed as a case of Brucellosis on the basis of positive serological test. He was treated there with doxycycline and inj. amikacin. His condition was improved and was afebrile for about one and half-months. But he again developed similar pattern of fever 25days back and was referred to Bangabandhu Sheikh Mujib Medical University (BSMM), Dhaka.

On admission his temperature was 99.5  $^{0}$  F, it occasionally rose to  $103^{0}$ F several times in a day associated with chills, rigorand profuse sweating during hospitalization. His BP was 120/75 mmHg, pulse 74 beat/min, regular. Systemic examination including precordium was unremarkable. His RT-PCR for SARS CoV 2 was negative, Hb was 11 gm/dl; WBC count  $4.47 \times 10^{6}$  / micro L with neutrophil count-55% and it remain normal, serum Ferritin was-1882ng/ml; lactic acid was-1.72 mmol/L; LDH was 248 U/L; RBS was 9.6 mmol/L, FBG 7.2 mmol/L - 2-hour postprandial glucose was  $10.5 \, \text{mmol/L} - \text{HBA1c-} 6.3 \, \%$ . Past medical history reveals he has been diagnosed type 2 DM for 4 years and diabetis was moderately controlled with taking tab.metformin 500mg bid.

His abdominal ultrasonogram and chest X ray was normal, ICT for malaria,kala-azar; antibody to Brucella, Rickettsia and Widal test came negative; there was also negative result of HIV antibody and Mantoux test.

Blood culture report was obtained which showed growth of *Staph.aureus* along with antibiotic susceptibility. Other 2 sets ofblood culture were sent to International Centre for Diarrhoeal Disease

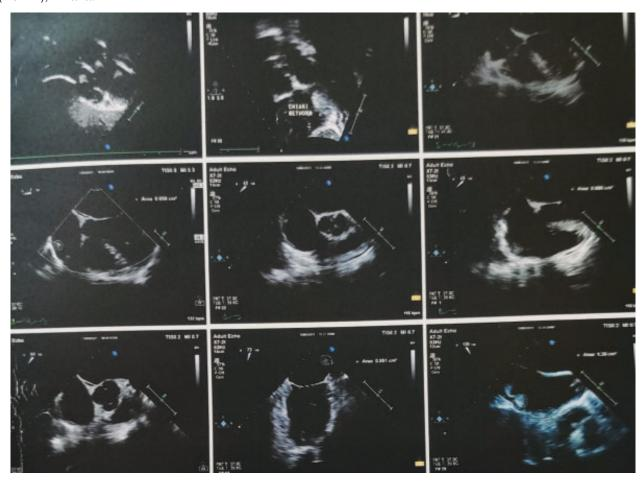

Fig.-1: Trans oesophageal echocardiogram before treatment

Research' Bangladesh (ICDDR, B) in both aerobic and anaerobic bottle.

Then a transoesophageal echocardiogram (TEE) was advised which revealed chiari network and irregular fluffy masses in RV and warfarin ridge of LA, also there were irregular fluffy mass in anterior leaflet of TV and sub-valvular structure present in tip of MV which was consistent with Subacute bacterial endocarditis (SBE).

Treatment was initiated with inj. Vancomycin 1gm twice daily intravenously and inj.Ceftriaxone 2gm twice daily intravenously as per susceptibilitypattern of initial blood culture report. After observing 48 hours of treatment initiation there was no improvement of symptoms (high grade fever with chills, rigor and diaphoresis).

In the meantime, one of the two blood culture sets obtained from ICDDR, B and there was no organism isolated.

After 5 days, ICDDRB sent the remaining blood culture report where they found Roseomonas *gilardii* and did antibiotic susceptibility, that showed sensitivity to amikacin,ceftazidime, cefepime, meropenem, piperacillin,ciprofloxacin,tigecycline;but resistant to colistin. Sensitivity for ceftriaxone was not performed what was being received by the patient.

Then treatment was initiated with inj.ciprofloxacin 200mg BD and inj.tigecycline 50mg BD with a loading dose of 100mg IValong with ongoing inj. vancomycin; and ceftriaxone was stopped.

After starting this new regimen patient's condition started to improve, and on 5<sup>th</sup> day onward of new antibiotic, patient became completely afebrile. Patients renal function was monitored and glycaemic control was maintained very meticulously during this treatment course. The patient recovered completely thereafter.

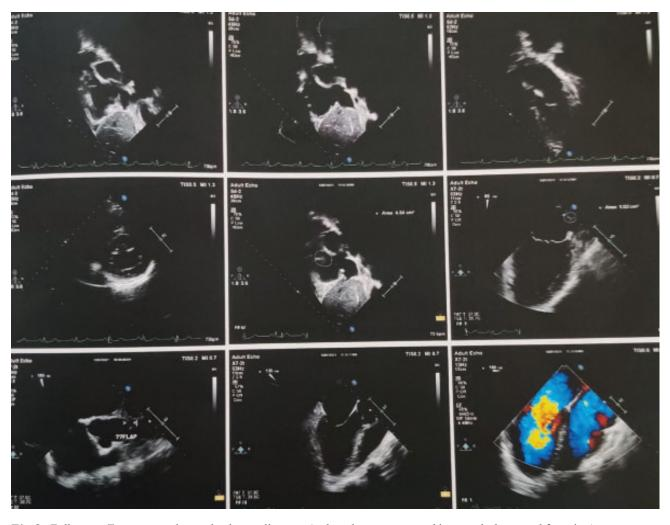

Fig 2: Follow up Trans oesophageal echocardiogram (valves become normal in morphology and function)

### Discussion:

Roseomonas contains six species: R.gilardii, R. cervicalis, R. fauriaeand unnamed genomospecies 4, 5 and 6.Among these six, R. gilardiiis is found commonly associated with human infection. ThoughRoseomonas is not so common, yet potentially bears the importance of disseminated infections, particularly in patient with coexisting illness. Most of the time it is isolated from blood in a patient with signs of sepsis.<sup>5</sup>

This bacterium grows very slowly and satisfactory growth require about 4 days of incubation in agar media. about the same duration noticed in our case that final comment about the colony required 5days.<sup>6</sup>

As the patient has history of hospital admission several time in past 6 months and received iv medication, so it could be hospital acquired as previous reports showed,Roseomonas cases may be either community-acquired or nosocomial. <sup>7</sup>

Reported case in several literature reveals R. infection the initial symptoms were indicative of sepsis . Furthermore, most the patients reported had underlying illness, which includes malignancy, chronic renal disease, inflammatory bowel disease, diabetes and so. However, the patient in our report had type 2 diabetes for 4 years and presented with features of systemic infection.<sup>7</sup>

R. gilardii is usually susceptible to amikacin, ciprofloxacin and frequently susceptible to imipenem, ticarcillin-clavulanate, ampicillin, and ceftriaxone<sup>7</sup>. In our case, the antimicrobial sensitivity results correlated well with these susceptibility pattern.

# Conclusion:

Roseomonas infection might present with a variety of clinical diseases including: bacteraemia, soft-tissue infection and bone or joint infection.<sup>7,8,9</sup> It may be overlooked from a clinical and microbiological perspective as for the rarity and less frequent case report of this bacteria.

That's why diagnosis of *Roseomonasgilardii* infection requires careful evaluation and consideration of rare infection and microbiological correlation like prolonged incubation in an appropriate culture environment and obtaining of characteristic pink, mucoid colonies. Despite the fact that this infection seems to occur in debilitated patients, mortality from R.gilardii infection is low and patients do usually recover completely with appropriate treatment.

In summary, our report might be helpful to therecognition of R. Gilardii for clinicians as well as

microbiologists and help to delineate its role as a human pathogen.

# Acknowledgments:

The authors are grateful to all doctors and staffs of Department of Internal Medicine, Bangabandhu Sheikh Mujib Medical University, Shahbag, Dhaka, Bangladesh

# Declaration of interest:

The authors report no conflict of interest.

# Funding:

The author(s) received no financial support for the research, authorship, and/or publication of this article. The patient is aware that there is no patient identifiable information provided in the article and has consented to this publication. The clinical tests were all done as part of clinical practice.

#### References:

- Ece G, Ruksen M, Akay A. Case report: cranioplasty infection due to Roseomonasgilardii at a university hospital in Turkey. Pan African Medical Journal. 2013; 14:162. https://doi.org/10.11604/pamj. 2013.14.162.2730. PMid:23819004 PMCid:PMC 3696469.
- Romano-Bertrand S, Bourdier A, Aujoulat F, Michon AL, Masnou A, Parer S, et al. Skin microbiota is the main reservoir of Roseomonas mucosa, an emerging opportunistic pathogen so far assumed to be environmental. ClinMicrobiol Infect. 2016 Aug;22(8): 737.e1-7. doi: 10.1016/j.cmi.2016.05.024. Epub 2016 Jun 3. PMID: 27269884. https://doi.org/10.1016/j.cmi.2016.05.024. PMid:27269884
- Struthers M, Wong J, Janda JM. An initial appraisal of the clinical significance of Roseomonas species associated with human infections. Clin Infect Dis. 1996 Oct;23(4):729-33. doi: 10.1093/clinids/23.4.729. PMID: 8909835. https://doi.org/10.1093/clinids/23.4.729. PMid:8909835
- Rihs JD, Brenner DJ, Weaver RE, Steigerwalt AG, Hollis DG, Yu VL. Roseomonas, a new genusassociated with bacteremia and other humaninfections. J ClinMicrobiol 1993; 31: 3275-83. https://doi.org/10.1128/jcm.31.12.3275-3283.1993. PMid:8308122 PMCid:PMC266400
- Gilardi GL, Faur YC. Pseudomonas mesophilica and an unnamed taxon, clinical isolates of pinkpigmented oxidative bacteria. J ClinMicrobiol. 1984 Oct;20(4):626-9. https://doi.org/10.1128/ jcm.20.4.626-629.1984. PMid:6490848 PMCid:PMC 271398
- 6. Shokar NK, Shokar GS, Islam J, Cass AR.Roseomonasgilardiiinfection: case reportand

- review. J Clin Microbiol2002 ;40 : 4789-91. https://doi.org/10.1128/JCM.40.12.4789-4791.2002. PMid:12454198 PMCid:PMC154581
- Han XY, Pham AS, Tarrand JJ, Rolston KV, Helsel LO, Levett PN. Bacteriologic characterization of 36 strains of Roseomonas species and proposal of Roseomonas mucosa spnov and Roseomonasgilardii subsproseasubspnov. Am J ClinPathol. 2003 Aug;120(2):256-64. https://doi.org/10.1309/731V-VGVC-KK35-1Y4J. PMid:12931556
- Nahass RG, Wisneski R, Herman DJ, Hirsh E, Goldblatt K. Vertebral osteomyelitis due to Roseomonas species: case report and review of the evaluation of vertebral osteomyelitis. Clin Infect Dis. 1995 Dec;21(6):1474-6. https://doi.org/10.1093/ clinids/21.6.1474. PMid:8749637
- Dé I, Rolston KV, Han XY. Clinical significance of Roseomonas species isolated from catheter and blood samples: analysis of 36 cases in patients with cancer. Clin Infect Dis. 2004 Jun 1;38(11):1579-84. https://doi.org/10.1086/420824. PMid:1515 6446