Case Report

Seborrheic keratosis of the nasal tip-an unusual case report

Abdullah Al Mamun¹, Dewan Mahmud Hasan²

Abstract

Seborrheic keratosis is a benign tumour of skin, a common hyperkeratotic lesion of the epidermis, that usually occurs in the trunk and less frequently in the extremities, face and the scalp. A 65-year old farmer presented with a long standing, slowly growing, firm, redbrown, polypoidal mass about 2×2.5 cm in size, located at the skin mucosa interfare of the tip of nose. The lesion was excised under general anesthesia and histopathologic examination showed seborrheic keratosis. Diagnosis is made on the basis of clinical & histopathological examination. Here, we discuss the clinical presentation, differential diagnosis, pathological diagnosis and management of such a case. There was no recurrence during a year follow-up.

Key Words: Keratosis, seborrheic, polypoidal mass

Introduction

Seborrheic keratosis is a common hyperkeratotic lesion of the epidermis that usually appears in the mid-life or older age. The trunk is the most common site, but lesions may also be found on the extremities, face and the scalp¹⁻³. Seborrheic keratosis (seborrheic wart, senile wart) is usually small and multiple. But large solitary lesions are very rare. Men and women are affected equally and most patients have multiple lesions that are often distributed symmetrically³.

The exact cause of seborrheic keratosis is unknown^{3, 4}. Predisposing factors are ageing, physical trauma, irritation, infection and host response ⁴⁻⁵. Seborrheic keratosis should be included in the differential diagnosis of nasal lesions, but this fact has not been made adequately clear in the otolaryngologic

- Assistant Registrar (ENT), MS (ENT), 300 Bed Hospital, Khanpur, Narayanganj, Bangladesh
- 2. Senior Consultant (ENT), 300 Bed , Spital, Khanpur, Narayanganj, Bangladesh

Address of Correspondence: Dr. Abdullah Al Mamun, Assistant Registrar (ENT), MS(ENT), 300BedHospital, Khanpur, Narayanganj, Bangladesh.email: mamunmail24@gmail.com; cell: +88-01711457470.

literature⁶. We will report a case in which a large solitary lesion affected the tip of nose.

Case Report

A 65-year old,male,farmer from a village in Jamalpur, for the last 12 years, has suffered from a blackish mass on the tip of nose, which has gradually increased in size. There were no other associated symptoms, such as pain or itching. On local examination there was a single, firm, blackish mass with a warty surface of 2× 2.5 cm in size was present on the tip of nose. The mass was pedunculated and with a broad base.

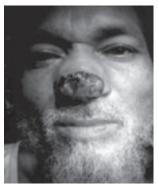

Fig-1: Bloody discharge & central ulceration of nasal growth with maggets.

It was not tender. It was centraly ulcerated and bloody discharge due to maggots' formation with well defined margin and no other site involvement of body. Other otorhinolaryngologic examination was within normal limits. Excisional biopsy under general anaesthesia was done with full thickness skin graft from right supraclavicular region.

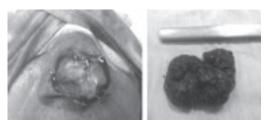

Figt-2,3: After excision of nasal growth

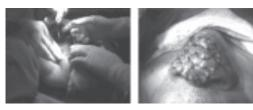

Fig-3,4: Taking full thickness skin graft & after placement of graft at the tip of nose.

Mass was sent for histopathological examination, report of which revealed seborrheic keratosis. Haematoxylin -Eosin stained sections showed basal cells of normal epidermis with variable amount of melanin pigment. The marked keratosis with keratin filled cyst and invagination of keratin in mass are suggestive of seborrheic keratosis.

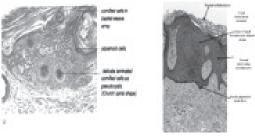

Fig-5, 6: Histopathological slide of nasal growth.

Based on all these findings, the diagnosis was made as seborrheic keratosis with an inverted growth pattern.

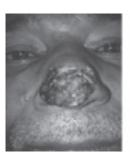



Due to good glycemic control, the post operative healing was adequate with the approximation of margins. Pt was followed in the immediate post operative period of 3,6,12 months. The course was uneventful.





Fig-9, 10: Post-operative after 6 & 12 months. Fig-7, 8: Post-operative after 14 days & 21 days.

Discussion

Seborrheic keratoses are flat, verrucous, polypoid or pedunculated lesions that measure generally 0.5 cm to 1 cm and vary in color, from tan-brown to black. The majority of the lesions are asymptomatic and have a well-circumscribed border⁷. The Leser-Trélat sign is the sudden onset of seborrheic keratoses or an increase in the number of lesions and may be associated with an underlying internal malignancy, usually adenocarcinoma of the stomach, colon or breast³. The clinical differential diagnosis

includes acrochordon, verruca vulgaris, follicular adnexal tumors, melanocytic tumors, and squamous or basal cell carcinoma^{2,8,9} .Therefore, histopathologic examination is critical to confirm clinical presentation. Removal of seborrheic keratosis may be necessary because of cosmetic choices or for associated symptoms such as pruritus, bleeding, inflammation or confirmation of clinical impression. Treatment options are cryosurgery, electrodesiccation, shave excision, carbon dioxide laser vaporization or surgical removal. Topical steroids can be used for irritated lesions for symptomatic relief^{2, 10} .Surgical removals should be reserved for lesions that are suspicious for malignancy. To our knowledge, seborrheic keratosis occurring in the nasal tip has not been reported previously in the literature. Clinicians should be aware of such unusual location of this lesion.

References

- 1. King R, Page RN, Googe PB. Desmoplastic seborrheic keratosis. Am J Dermatopathol 2003; 25:210-4.
- Anderson PJ, Zuk JA, Rao GS, Berry RB. Squamous cell carcinoma arising within seborrheic keratosis. Plast Reconstr Surg 1998; 102:453-5.
- 3. Kyrmizakis DE, Vrentzos EE, Papadakis CE, Chroniaris NE, Bizakis JG, Amanakis ZE. Seborrheic keratosis of the auricle: report of an unusual case. Ear Nose Throat J 2002;81:107-9.

- Furue M, Kohda F, Duan H, Uchi H, Kato Y, Kiryu H, et al. Spontaneous regression of multiple seborrheic keratoses associated with nasal carcinoma. Clin Exp Dermatol 2001; 26:705-9.
- Gushi A, Kanekura T, Kanzaki T, Eizuru Y. Detection and sequences of human papillomavirus DNA in nongenital seborrhoeic keratosis of immunopotent individuals. J Dermatol Sci 2003;31: 143-9.
- 6. Sen, M.K. (1994) Seborrheic keratosis of the pinna. *In- dian Journal of Otolaryngology and Head and Neck Surgery*, 46, 156-157.
- 7. Pierson D, Bandel C, Ehrig T, Cockerell CJ. Benign epidermal tumors and proliferations. In: Bolognia JL, Jorizzo J, Rapini RP, editors. Dermatology. New York: Mosby; 2003. p. 1697-717.
- Akasaka T, Kon S. Two cases of basal cell carcinoma arising in seborrheic keratosis. J Dermatol 1997;24: 322-7.
- Thomas I, Kihiczak NI, Rothenberg J, Ahmed S, Schwartz RA. Melanoma within the seborrheic keratosis. Dermatol Surg 2004;30(4 Pt 1):559-61.
- Lambert PR, Fechner RE, Hatcher CP. Seborrheic keratosis of the ear canal. Otolaryngol Head Neck Surg 1987; 96:198-201.