Clinical Images

An Old Lady with Shortness of Breath

MOHAMMAD ASHIK IMRAN KHAN,¹ HAM NAZMUL AHASAN,² MD. TITU MIAH,³ MD. SHAHRIAR MAHBUB¹

A 55 years old normotensive lady presented with progressive shortness of breath and palpitation for 2 months, orthopnoea and dry cough for the last 7 days. Physical examination revealed her pulse rate was 112 bpm, in atrial fibrillation, a systolic flow murmur all over precordium. and bilateral basal crackles. No thyroid swelling was present in front of her neck. On routine chest X ray a homogenous opacity in right upper and mid zone was present (Fig.-1), revealing the

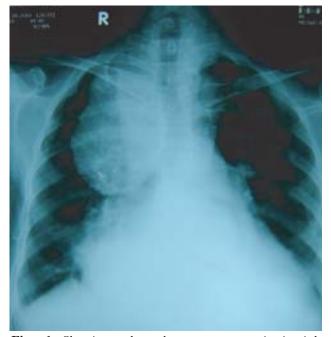

Fig - 1: Showing a dense homogenous opacity in right upper and mid zone.

possibility of retrosternal goiter. Her thyroid hormone profile showed features of hyperthyroidism (TSH < .04 mIU/L, FT₄-210 nmol/l, FT₃-7 nmol/l). Thyroid scan could not be done as patient declined to perform any further investigations.

After a short period of antithyroid therapy and optimized treatment of heart failure, her symptoms improved significantly. Congestive heart failure has been noted in only 6% of patients with hyperthyroidism. ^{1, 2} Heart failure can occur without any underlying organic heart disease in these patients, solely caused by atrial fibrillation. Underlying mechanism may be due to a decline in myocardial contractility, left ventricular ejection fraction and an increase in ventricular dimensions.³ Systolic dysfunction in these patients usually reversible once a euthyroid state is reestablished but is not a rule. ³

Acknowledgement

Dr. Munawwar Alamgir Khan

Conflict of Interest: None

References:

- Summers VK, Surtees SJ. Thyrotoxicosis and heart disease. Acta Med Scand 1961; 169-171
- Goldman LE, Sahlas DJ, Sami M. A case of thyrotoxicosis and reversible systolic cardiac dysfunction. Can J Cardilog 1999; 15:811-814.
- Ikram H. The nature and prognosis of thyrotoxic heart disease. Q JMed 1985; 54:19–28

- 2. Professor, Department of Medicine, Dhaka Medical College
- 3. Assistant Professor, Dhaka Medical College
- 4. FCPS (Medicine) course student, Dhaka Medical College

Correspondence : Dr. Mohammad Ashik Imran Khan, Post Graduate Trainee, Dhaka Medical College Hospital, Dhaka. E mail: ashikmrn@yahoo.com

^{1.} Post-graduate trainee, Department of Medicine, Dhaka Medical College