Original Article



Study On Outcome of Different Combination of Dexamethasone, Hyaluronidase and Placental Extract for Treatment of Oral Submucous Fibrosis

Md Habibul Hasan¹, Md. Shahidul Islam², Manjur-E- Mahmud³, Ismat ara Haider⁴, Fatema Begum⁵.

Abstract

Background: Oral submucous fibrosis is a chronic debilitating disease of the oral cavity characterized by inflammation and progressive fibrosis of the submucosal tissues. It is a precancerous condition of the oral mucosa characterized by excessive production of collagen leading to inelasticity of the oral mucosa and atrophic changes of the epithelium. A wide range of treatment including drug management, surgical therapy, and physiotherapy have been attempted till date, with varying degrees of benefit, but none have been able to cure this disease. Objectives: To evaluate the efficacy of Intralesional 'Dexamethasone Plus Hyaluronidase plus Placental extract in comparison to intralesional injections of 'Dexamethasone plus Hyaluronidase in the management of OSMF patients. Materials and Methods: Thirty patients with OSMF were randomly divided equally into two groups. Fifteen patients in 'Dexamethasone plus Hyaluronidase(Group-I)' group received biweekly intralesional injections of Dexamethasone (4mg/ml) plus Hyaluronidase 1500 IU in buccal mucosa for a period of 12 weeks. Other Fifteen patients in'Dexamethasone plus Hyaluronidase plus placental extract (Group-II)' group received biweekly intralesional injections of Dexamethasone (4mg/ml) plus Hyaluronidase 1500 IU plus placental extract in buccal mucosa for a period of 12 weeks. Parameters taken in the study were burning sensation, and mouth opening. Descriptive statistics, paired t test and unpaired t test were used for statistical analysis. Results: The pre- and post-treatment Differences were found to be statistically not significant for both the groups (p<0.001) and for both the treatment outcomes. **Conclusion:** In the present study, the efficacy of Intralesional 'Dexamethasone Plus Hyaluronidase plus Placental extract' showed no superiority over intralesional injections of 'Dexamethasone plus Hyaluronidase' in the management of OSMF patients.

Key words: Anti-fibrotic, Mouth Opening, oral Submucous Fibrosis (OSMF).

Date of received: 20.08.2018.

Date of acceptance: 25.02.2019.

KYAMC Journal.2019;10(2):77-80.

DOI: https://doi.org/10.3329/kyamcj.v10i2.42783

Introduction

Oral Submucous Fibrosis (OSMF) is a debilitating but preventable oral disease. Oral submucous fibrosis is a chronic insidious disease and a well recognized pre-malignant condition of the oral cavity characterized by inflammation and a progressive fibrosis of the lamina propria and deeper connective tissues. Although occasionally preceded by vesicle formation, it is always associated with juxta-epithelial inflammatory reaction followed by a fibroelastic change of lamina propria with epithelial atrophy leading to stiffness of oral mucosa, causing trismus. The condition is seen predominantly in residents of Asia with more prevalence in

India. OSMF has also been found in Nepal, China, Thiland and South Vietnam.³ OSMF has a multifactorial etiology. Chilli consumption, nutritional deficiency states, areca nut chewing, genetic susceptibility, autoimmunity & collagen disorders have been suggested to be involved in the pathogenesis of this condition.⁴ The main etiological agent causing the disease is confirmed as arecoline in arecanut.⁵ It is considered as a disorder of collagen metabolism and is characterized by increased production and decreased degradation of collagen fibers.⁶ This leads to inelasticity of the oral mucosa and atrophic changes of the epithelium.⁷ Thick inelastic rope like fibrous bands appear vertically in the

- 1. Assistant Professor, Oral & Maxillofacial Surgery, Dental Unit, Rajshahi Medical College, Rajshahi, Bangladesh.
- 2. Associate Professor & HOD, Dental Unit, Khwaja Yunus Ali Medical College & Hospital, Enayetpur, Sirajganj, Bangladesh.
- 3. Junior Consultant, Oral & Maxillofacial Surgery, Chattogram Medical College Hospital, Chattogram, Bangladesh.
- 4. Professor & Head, Oral & Maxillofacial Surgery, Dhaka Dental College, Dhaka, Bangladesh.
- 5. Lecturer, Dental Unit, Rajshahi Medical College, Rajshahi, Bangladesh.

Correspondence: Dr Md. Habibul Hasan, Assistant Professor, Oral & Maxillofacial Surgery, Dental Unit, Rajshahi Medical College, Rajshahi, Bangladesh. Mobile: +88001726069939, E- mail:marrshall69@gmail.com

buccal mucosa, along the contours of the faucial pillars and around the entire circle of lips thus leading to trismus.⁸ The fibrosis also leads to difficulty in mastication, speech and swallowing, pain in the throat and the ears, burning sensation on taking spicy food, excessive salivation.⁹ The most common sign of oral submucous fibrosis is the presence of palpable bands in the oral mucosa, especially in the buccal mucosa. Other features of this condition are diffuse blanching of the mucosa, hyperpigmented areas adjacent to zones with loss of pigment, loss of tongue papillae, a leathery consistency of the mucosa etc. The risk of the development of oral squamous cell carcinoma (SCC) is observed.

Various treatment modalities have been tried to treat patients suffering from this disease. 10 Medical interventions include dietary supplementation with vitamins, antioxidants, corticosteroid therapy, proteolytic agents such as hyalronidase and placental extracts and anticytokines. 11 Surgical intervention is sometimes needed. Severe trismus and refractory cases are treated by surgical excision of fibrous bands.² The main goal of the treatment of OSMF is to reduce trismus and burning sensation. One of the important therapeutic modalities is intralesional injection therapy. The most commonly used intralesional agents are placental extract, corticosteroids and hyaluronidase. The mechanism of action and therapeutic efficacy vary from one drug to another and their combinations used.¹² Steroids have anti-inflammatory action which helps to provide symptomatic relief. It also has antifibrotic activity and prevents fibrosis by decreasing fibroblastic proliferation and deposition of collagen.1 Hyaluronidase causes breakage and dissolution of fibrous bands thus providing relief from the condition.14 It acts by breaking down hyaluronic acid.

Materials and Method

This was an interventional study. The study was conducted in different dental clinic and Dental unit of Rajshahi Medical College, Rajshahi during the last Two years time. This study is intended to compare the efficacy of Intralesional 'Dexamethasone Plus Hyaluronidase plus Placental extract in comparison to intralesional injections of 'Dexamethasone plus Hyaluronidase in the management of OSMF patients. Prior to conducting the study, the subjects were explained the need for the study and a written consent was taken from them. Patients who were not taking any medications for OSMF previously were only included in the study. Patients with known systemic diseases such as bleeding and clotting disorders, cardiac disorders, diabetes mellitus, renal or hepatic disorders, collagen diseases like scleroderma, thromboembolic disorders were excluded from the study. Also Patients not willing to participate in study or not ready to quit the use of quid were excluded from study. Patients having clinical or histological evidence of malignant change, extension of the disease either onto the pharynx or floor of mouth were also excluded. Patients having history of recent myocardial infarction, uncontrolled hypertension, diabetes, peptic ulcer, tuberculosis, and cirrhotic liver disease were all excluded as steroids can potentially worsen the aforementioned conditions. A detailed case history of the patient with emphasis on their habits (chewing betel nut, pan parag, guthkha etc.) was taken. Clinical examination conducted and was recorded on a standard proforma. VAS scale was used to record the severity of burning sensation in the patients, with the severity of symptoms extending from a numerical 0 (no pain or discomfort) to 10 (severe most pain /discomfort). Patients' maximum mouth opening was measured by measuring the distance between the centre of incisal edges of maxillary central incisors and mandibular central incisor at maximum opened mouth position.¹⁸ A clinical diagnosis of OSMF was made and the patients were graded clinically according to the classification of Ranganathan K et al.27 The subjects were counseled to guit the habit during the study period. Thirty patients in the age group of (50-70 years), thus diagnosed as having OSMF, were included in the study and were divided randomly into two groups for the purpose of treatment. The study was conducted to evaluate the efficacy of Intralesional 'Dexamethasone plus Hyaluronidase plus Placental extract' in comparison to intralesional injections of 'Dexamethasone plus Hyaluronidase' in the management of OSMF patients.

Thirty patients with OSMF were randomly divided equally into two groups. 15 patients in 'Dexamethasone plus Hyaluronidase' group received biweekly intralesional injections of Dexamethasone (4mg/ml) plus Hyaluronidase 1500 IU in buccal mucosa for a period of 12 weeks. Other 15 patients in'Dexamethasone plus Hyaluronidase plus placental extract' group received biweekly intralesional injections of Dexamethasone (4mg/ml) plus Hyaluronidase 1500 IU plus placental extract in buccal mucosa for a period of 12 weeks. Parameters taken in the study were burning sensation, and mouth opening. Descriptive statistics, paired t test and unpaired t test were used for statistical analysis.

Result

Among the thirty patients the maximum age range was 70 and lowest range was 40 (Table I). Among the studied patients was more (67%) than the male (33%) patients (Table II). Burning Sensation, Whitening of the oral mucosa, Restriction of the mouth opening, Ulceration of oral mucosa are the main presentation of Oral Submucous Fibrosis (Figure 1). The preand post-treatment Differences were found to be statistically not significant for both the groups (p<0.001) and for both the treatment outcomes.

Table I: Age distribution of the patients (n=30)

Variables	Years	Percentage (%)	
Age	40-50	60	
C	50-60	30	
	60-70	10	

Table II: Sex distribution of the patients (n=30)

Variables	Number of Patients	Percentage (%)
Male	10	33
Female	20	67

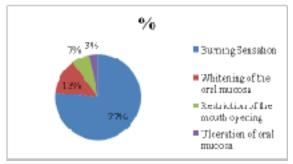

Figure 1: Manifestations of the studied patients (n=30)

Table III: Outcome of the patients in Group I (Two Drugs regime) (n=15)

		Improve			
Variables Burning Sensation		Whitening of the oral mucosa	Restriction themouth opening	of Ulceration of oral mucosa	Percentage (%)
Follow up at 6 months	10	1	1	0	85.75
Follow up at 9 months	5	1	0	0	13.25
Follow up at 12 months	0	0	0	0	0.00
Follow up at 18 months	0	0	0	0	0.00

Outcome of two drugs regime at 6th, 9th, 12th, 18th month.

Table IV: Outcome of the patients in Group II (Three Drugs regime) (n=15)

		Impro	vement of the	patients	
Variables Bu	Burning Sensation	Whitening the oral mucosa	of Restriction the mouth opening	of Ulceration or all much	on of Percentage
Follow up 6 months	at 8	0	0	0	85.75
Follow up 9 months	4	0	0	0	6.25
9 months Follow up	2	1	0	0	4.25
12 months Follow up 18 months	at	1	1	0	2.75

Outcome of two drugs regime at 6th, 9th, 12th, 18th month.

Table V: Comparison between the improvement proportions of two groups:

Follow up	Percentage of Improved Patients		P value	
6 months	Group I	Group II	1.0	
	85.75	85.75	0.5252	
9 months	13.25	6.25		
12 months	0	4.25	0.4275	
18 months	0	2.75	0.5249	

Disscussion

OSMF is a chronic debilitating condition with a high risk of malignant transformation. It is a chronic disease and differs in symptoms and severity at every stage.17 Many surgical and therapeutic treatments have been tried for the cure of OSMF, but still no definitive or widely accepted treatment is currently available. Intralesional injections of drugs like dexamethasone, triamcinolone, hyaluronidase and placental extract have shown relief from the symptoms and improvement in the mouth opening in patients with OSMF. Various combinations of drug regimens have been used in the treatment of OSMF and each drug has a different mechanism of action.⁷ Among the thirty patients the maximum age range was 70 and lowest range was 40. All of the patients had habit of chewing gutkha, pan, areca nut. This finding was similar to that of Aara et al., Bhatta et al Shah et al. 21-23 This finding emphasizes the role of areca nut as the main etiologic factor for OSMF.23 In the present study, increase in mouth opening and reduction in burning sensation were considered as two basic parameters to compare the efficacy of both the regimen. Statistically significant improvement was observed both in mouth opening and burning sensation with the use of hyaluronidase+dexamethasone combination indicating the efficacy of this regimen in the treatment of OSMF. When the therapeutic efficacy of both the regimen was compared, it was not statsitiscally significant in term of Burning Sensation, Whitening of the oral mucosa, Restriction of the mouth opening and Ulceration of oral mucosa.

Conclusion

It was an intervention study of with small sample size, which doesn't reflect the scenario of the whole country. In the present study, the efficacy of Intralesional 'Dexamethasone Plus Hyaluronidase plus Placental extract' showed no superiority over intralesional injections of 'Dexamethasone plus Hyaluronidase' in the management of OSMF patients.

References

- 1. Jaitley S, Agarwal P, Upadhyay R. Role of oral exfoliative cytology in predicting premalignant potential of oral submucous fibrosis: A short study. Journal of cancer research and therapeutics. 2015; 11(2): 471-474.
- Devesh T, Sunil D, Tripathi YC. Oral Submucous fibrosisi(OSMF): Premalignant threat to humanity with special reference to India. SMU Medical Journal. 2015; 2(1):281-290.
- 3. Anil S, Beena VT, Oral submucous fibrosis in 12 -year old girl: case report. Journal of Paediatric dentistry. 1993; 16(2):120-122.
- 4. Murti PR, Bhonsle RB, Gupta PC, Daftary DK, Pindborg JJ. Mehta F S. Etiology of oral submucous fibrosis with special reference to the role of arecanut chewing. J Oral Pathol. Med. 1995; 24: 145-152.

 Ekanayaka RP, Tilakaratne WM. Oral Submucous Fibrosis: Review on mechanisms of pathogenesis and malignant transformation. J Carcinogene Mutagene.2013;1-11

- Gupta J, Shrinivasan SV, Daniel JM. Effiacy of betamethasone, placental extract and hyaluronidase in the treatment of OSMF: a comparative study. E-Journal of Dentistry 2012;2(1):132-135.
- Neupane GP, Rai M, Rathore RS, Bhargava VK, Mahat AK,Dhami DB. Comparative Study of Intralesional Dexamethasone Plus Hyaluronidase & Oral Colchicine in Patients with Oral Submucous Fibrosis. Journal of Nepalgunj Medical College. 2016;14(2):60-65.
- De Wall J, Oliver A, Van Wyk CW, Maritz JS. The fibroblast population in oral submucous fibrosis. J Oral Pathol Med. 1997; 26: 69-74.
- Aryawardana A, Athukorala ADS, Arulanandam A. effect of betal chewing, tobacco smoking and alcohol consumption on oral submucous fibrosi: A case- control study in Srilanka. J Oral Pathol Med. 2006; 35: 197-201.
- Pindborg JJ, Bhonsle RB, Murti PR, Gupta PC, Daftary DK, Mehta FS. Incidence and early forms of oral submucous fibrosis. Oral Surg. 1980; 50 (1): 40-44.
- 11. Fareedi MA, Prasant MC, Ashok P, Vinit A, Safiya T, Rashmi D. Oral submucous fibrosis: medical management. GJMEDPH 2012;1(1): 12-19.
- Naik SM, Appaji MK, Goutham MK. Comparative study of intralesional triamicinolone acetonide and hyaluronidase Vs placental extract in 60 cases of oral submucous fibrosis. Indian Journal of Head and Neck Surgery. 2012; 3(2):59-65.
- 13. Venkatesh E. Role of corticosteroids in dentistry. Archives of Dental Sciences. 2010; 1(1):03-11.
- Kakar PK, Puri RK, Venkatachalam VP. Oral submucous fibrosis-treatment with Hylase. J Laryngol Otol. 1985;99(1):57-59.
- 15. Segovia A, Niembro RF, Ibanez KG, Alcocer G, Tamayo P. Long term evaluation of colchicine in the treatment of scleroderma. J Rheumatol. 1979;6:705-712.
- Sapadin AN, Fleischmajer R. Treatment of Scleroderma. Arch Dermatol. 2002;138:99-105.
- 17. Diegelmann RF, Peterkofsky B. Inhibition of collagen secretion from bone and cultured fibroblasts by microtubular descriptive drugs. Proc Nat Acad Sci U S A. 1972;69:892-896.

- Shwetha v, Brahamakumari YD. Efficacy and safety assessment of oxitard, a herbal antioxidant in oral submucous fibrosis- an observational clinical study. Indian Journal of Medical Research and Pharmaceutical Sciencs. 2016;3(7):48-53
- 19. Ali FM, Khare A, Bai P, Dungrani H, Purohit JN, Kumar S. A comparative study [9]of drug regimen of dexamethsone, hyaluronidase and placental extract with triamcinolone acetonide, hyaluronidase and placental extract in the intralesional injection treatment of oral submucous fibrosis. J Res Adv Den. 2015;4(1):1-6.
- Mulk BS, Deshpande P, Velpula N, Chappidi V, Chintamaneni R, Goyal S. Spirulina and Pentoxyfilline - A Novel Approach for Treatment of Oral Submucous Fibrosis. Journal of Clinical and Diagnostic Research. 2013 Dec, Vol-7(12): 3048-3050.
- Aara A, Vani C, Satishkumar GP, Reddy VM, Shreekanth K, Ibrahim M. Comparative study of intralesional dexamethasone, hyauluronidase, and oral pentoxifylline in patients with oral submucous fibrosis. Globa I Journa I Of Medi ca I Research. 2012;12(7): 1-13.
- 22. Bhatta R, Pyakurel M. Clinical Profile of Oral submucous fibrosis. Nepalese Journal of ENT Head and Neck Surgery. 2014; 5(1):5-7
- 23. Shah PH, Venkatesh R, More CB, Vassandacoumara V. Comparison of Therapeutic Efficacy of Placental Extract with Dexamethasone and Hyaluronic Acid with Dexamethasone for Oral Submucous Fibrosis-A Retrospective Analysis. Journal of Clinical and Diagnostic Research. 2016 Oct;10(10): 63-66.
- 24. Krishnamoorthy B, Khan M. Management of oral submucous fibrosis by two different drug regimen: A comparative study. Dent Res J. 2013;10:527-532.
- Guttadauria M, Diamond H, Kaplan D. Colchicine in the treatment of scleroderma. J Rheumatol. 1997;4:272-276.
- Malkinson FD. Colchicine. Arch Dermatol. 1982;118:453-457
- Ranganathan K, Mishra G. An overview of classification schemes for oral submucous fibrosis. Journal of oral and maxillofacial pathology. 2006;10(2):55-58.