

Microbes and Health ISSN: 2226-0153 (Print) 2305-3542 (Online) http://journal.bsvmph.org/

> Microbes and Health, December 2012, 1(2): 58-61 DOI: 10.3329/mh.v1i2.14091

# Winterfield 2512 G-61 Strain of IBDV Vaccine (CEVAC<sup>®</sup> IBD L) Showed Reduced Pathogenicity in Commercial Chickens

# Mohammad Abu Sayed Khan\*<sup>1</sup>, Md. Nazrul Islam<sup>1</sup>, S. M. Harun-ur-Rashid<sup>1</sup> and Mir Rowshan Akter<sup>2</sup>

<sup>1</sup>Department of Pathology & Parasitology, Hajee Mohammad Danesh Science and Technology University, Dinajpur-5202, Bangladesh <sup>2</sup>Department of Microbiology, Hajee Mohammad Danesh Science and Technology University, Dinajpur-5202, Bangladesh

\*Corresponding author's e-mail: sayed vet77@yahoo.com

[Received: 20 November 2012, Revised: 12 December 2012, Accepted: 18 December 2012]

# ABSTRACT

A live, freeze-dried commercial vaccine prepared from the "Winterfield 2512 G-61 strain" of infectious bursal disease virus (IBDV) was tested for it's pathogenicity in commercial chickens. A total of 200 unvaccinated Cobb-500 chicks obtained commercial sources, raised in relative isolation from day old chick (DOC) were used in the experiment. A total of 3 chicks were randomly collected from the experimental flock on day 11 (D<sub>11</sub>), D<sub>13</sub>, D<sub>15</sub>, D<sub>17</sub>, D<sub>20</sub> D<sub>23</sub> and D<sub>26</sub>. The vaccine was administered through drinking water at D<sub>11</sub> and the booster was also given on D<sub>17</sub> through drinking water. All the sampled birds were euthanized for necropsy. The visible gross morbid lesions, bursa-body weight ratios and histomorphology including bursal lesion scores were recorded following necropsy and histopatholog. An infected flock was included in this study for comparison. Data of bursa-body weight ratios in relation to bursal lesion scores was analyzed statistically. No detectable gross lesions were found during necropsy and bursa-body weight ratios were  $2.75\pm0.60$ ,  $2.71\pm0.39$ ,  $2.44\pm0.42$ ,  $3.39\pm0.13$ ,  $2.58\pm0.55$ ,  $2.15\pm0.16$ ,  $2.41\pm0.28$  and  $2.45\pm0.09$  on D<sub>11</sub>, D<sub>13</sub>, D<sub>15</sub>, D<sub>17</sub>, D<sub>20</sub>, D<sub>23</sub> and D<sub>26</sub>, respectively. Histopathological lesions were characterized as varying degrees of lymphoid depletion, and the bursal lesion scores were  $0.67\pm0.33$ ,  $0.67\pm0.33$ ,  $2.00\pm0.58$ ,  $0.67\pm0.33$ ,  $1.0\pm0.00$ ,  $0.67\pm0.33$  on D<sub>11</sub>, D<sub>13</sub>, D<sub>15</sub>, D<sub>17</sub>, D<sub>20</sub>, D<sub>23</sub> and D<sub>26</sub>, respectively. The vaccine virus showed reduced levels of pathogenicity in broiler chickens. No disease outbreaks were noted in the vaccinated group, but significant changes were found in the naturally infected flock.

Keywords: Winterfield 2512 G-61 strain, IBDV vaccine, pathogenicity

# Introduction

Gumboro disease (Infectious bursal disease/IBD) is a highly contagious viral disease of young chickens causing severe bursal lesions followed by immunosuppression (Lukert and Saif, 2003). IBD virus (IBDV), belonging to the genus Birnavirus (sub-genus Avibirnavirus, family Birnaviridae), is the causative agent of IBD. There are two distinct serotypes of IBDV: serotype1 and serotype 2. Both serotypes can infect chickens and turkeys, but clinical disease is recognized only in chickens (Yamaguchi et al. 1996). Serotype 1 has four pathotypes: classical virulent, attenuated strains, very virulent and antigenic variant (Van den Berg, 2000; Lukert and Saif, 2003), and related immunosuppression (Faragher et al., 1974). IBDV is exclusively a lymphotrophic virus targeting and destroying the growing B lymphocytes bearing cell-surface IgM (Hirai et al., 1979), and thereby developing a severe morphological alteration of Bursa of Febricius (BF) and producing a profound immunosuppression (Raue et al., 2004). There is no alternative to vaccination in the prevention of IBD, although clinical outbreaks in vaccinated flocks are also reported (Raue et al., 2004). In order to control IBD with live virus vaccine, it is critical to vaccinate commercial chickens that have maternal antibodies. Live vaccines have the ability to overcome the maternal antibodies at certain levels, and vaccination during low maternal antibody titres result in better immune response than when administered in the presence of high maternal

**To cite this article:** Khan MAS, MN Islam, SMH Rashid and MR Akter, 2012. Winterfield 2512 g-61 strain of IBDV vaccine (CEVAC<sup>®</sup> IBD L) showed reduced pathogenicity in commercial chickens. Microbes Health, 1(2): 58-61.

-

© 2012 Microbes and Health. All rights reserved

antibody titres (Giasuddin et al., 2003).

Neutralization of vaccine virus by pre-existing antibodies is considered to be one of the major factors causing vaccination failure. To overcome this problem, vaccine containing higher residual pathogenicity was developed to withstand the neutralizing effects of maternal antibodies. The antigenic variation among viruses may also cause vaccination failure, particularly when antigenic structures between field and vaccine strains differ widely (Van den Berg, 2000). No vaccine based on vvIBDV is yet commercially available. The immunogenicity of viruses may differ between strains. The intermediate vaccine strain produce moderate to severe bursal lesions as previously reported by others (Abdel-Alim and Saif, 2001). The better protection observed with more virulent strains of IBDV is attributed to increased antigenic stimulation based on higher and longer replication in lymphoid tissues. The time of vaccination, type of the vaccine, maternally derived antibodies in the progeny chicks and pathogenicity of IBDV field challenge are the important factors determining the efficacy of the vaccination (Lukert and Saif, 2003). The present study has been carried out to determine the degree of pathogenicity of the Winterfield 2512 G-61 strain of IBDV used in CEVAC® IBD L vaccine in commercial chickens.

#### **Materials and Methods**

# Experimental chickens, research area and research period

A total of 500 unvaccinated Cobb-500 Day Old Chicks (DOC) were selected from a commercial poultry farm in Saidpur, Nilphamari, Bangaldesh. Poultry rearing and vaccination was

#### Vaccine and Vaccination

The Winterfield 2512 G-61 strain of IBDV, a live freeze-dried form of the isolate, was obtained directly from the ACI, Bangladesh Ltd., veterinary product seller and stored at 4°C until used. The virus was propagated in embryonated chicken eggs obtained from specific-pathogen-free (SPF) flocks.

The vaccine was administered in drinking water to the broiler chicks from 10 to 18 days of age, depending on the level of maternally derived antibodies (MDA) present. The dose of vaccine, route of administration and other instructions were strictly followed as per manufacturer and the factors related to vaccine breaks were avoided. Serological levels of MDA, however, could not be confirmed due to laboratory limitation before vaccination of the experimental chickens of the present study.

#### Management of chickens

The birds were reared in relative isolation. The room was thoroughly cleaned by sweeping and then washing with tap water using hose pipe connected with a tap. The room was disinfected with a household phenolic disinfectant (Phenyl) and fumigated before placing the DOC. Relatively optimum temperature in the brooder house was maintained using electric bulbs in required number and at required distances. Rice husk was the litter material which was placed at a 2-3 inch depth and was replaced as needed following wetting either by faeces, water or by both. For the first week white paper was placed in the brooder which was replaced regularly. Feeding and watering was ad libitum. For the first two days birds were maintained on suji (a coarse flour of wheat) followed by commercial broiler starter and grower feed. In addition, electrolytes and vitamins were given in water from time to time until selling. Entry to the house was restricted. Disinfectant foot baths were compulsory during entry and exit.

# Sampling and experimental design

The birds were collected from the flock, and brought to the Department of Pathology and Parasitology for the necessary laboratory examination as per as experimental design outlined in Table 1.

# Necropsy and bursa-body weight (B/BW) ratio

Necropsy was performed at the Pathology Laboratory of HSTU, Dinajpur as per standard procedure (Charlton, 2000). Each bird was weighed before euthanasia, and the visible gross morphological lesions were recorded. The Bursa of Fabricius was weighed and the average bursa-body weight ratio was determined as per the Tanimura *et al.*, (1995) formula:

B/BW ratio =  $\frac{\text{Bursal weight in grams}}{\text{Live body weight of individual bird in grams}} \times 100$ 

# Where B= Bursa and BW= Body weight.

The bursae of the naturally infected birds were collected and compared with the vaccinated flocks based on age of the experimental groups.

#### Histopathological study and scoring of bursal lesions

During necropsy, bursa of Fabricius was collected and preserved in 10% formalin for histopathological studies. The fixed tissue samples were further processed, embedded with paraffin, sectioned and stained with haematoxylin and eosin (H & E) as per standard method (Luna, 1968). The slides were studied under a light microscope at various magnifications. The bursal lesions were recorded and scored on the basis of the following criteria (Raue *et al.*2004): apparently normal lymphoid follicles (score 0), mild lymphoid depletion (score 1), moderate lymphoid depletion (score 2), severe lymphoid depletion (score 3) and atrophy of follicles with or without cystic spaces (score 4).

#### Statistical analysis of bursal lesion scoring

The raw data were recoded, entered and sorted using the MS Excel. The experimental data were calculated by the SPSS (Statistical Package for Social Sciences) (Version 11.5) for analysis. Mean differences were done by F test, t test and chi square test.

#### Results

#### Clinical examination of the experimental flocks

There was no visible clinical manifestation in birds of the vaccinated flock. Birds typically affected with IBD showed varying degrees of appetite loss, reluctance to move, drowsiness, severe depression, whitish diarrhoea and death.

# Gross pathological examination

Gross lesions of the vaccinated flock were indistinct but the affected flock showed swollen, oedematous, haemorrhagic and atrophied bursae. Varying degrees of haemorrhages were found in the thigh and breast muscles, and at the junction between the gizzard and proventriculus.

#### Bursa-body weight ratios

The bursa-body weight ratios for the vaccinated flock were 2.75 $\pm$ 0.60, 2.71 $\pm$ 0.39, 2.44 $\pm$ 0.42, 3.39 $\pm$ 0.13, 2.58 $\pm$ 0.55, 2.15 $\pm$ 0.16 and 2.41 $\pm$ 0.28 on D<sub>11</sub>, D<sub>13</sub>, D<sub>15</sub>, D<sub>17</sub>, D<sub>20</sub>, D<sub>23</sub> and D<sub>26</sub> respectively that differed significantly. The unvaccinated infected flock's values on D-23 were 2.453 $\pm$ 0.09 (Table 2).

# Histopathology and bursal lesion scores

Histopathological features of the bursa of Fabricius are presented in Figure 1. Most bursal follicles were apparently normal and characterized as having unifom cellular concentrations in the follicles. Mild depletion of lymphoid cells were also found in some follicles in the same examined bird. Moderate depletion of lymphoid cells was found in few bursal follicles. Severe lymphoid depletion of lymphoid cells was also found in fewer follicles. Follicular atrophy without the development of follicular cysts was also observed, but this histopathological characteristic was more prevalent in the flocks showing typical outbreak of Gumboro.

Bursal lesion scores for the vaccinated birds were  $0.67\pm0.33$ ,  $0.67\pm0.33$ ,  $2.00\pm0.58$ ,  $0.67\pm0.33$ ,  $1.00\pm0.00$ ,  $0.67\pm0.33$  and  $0.33\pm0.33$  and on D<sub>11</sub>, D<sub>13</sub>, D<sub>15</sub>, D<sub>17</sub>, D<sub>20</sub>, D<sub>23</sub> and D<sub>26</sub> respectively, and these differed significantly (P<0.01). The score for the naturally infected birds was  $3.33\pm0$  on D<sub>23</sub> (Table 3).

#### Discussion

Pathogenicity of the Gumboro vaccine (CEVAC<sup>®</sup> IBD L) used in this study, was evaluated in commercial broiler chickens and showed relatively reduced pathogenicity in the broiler chickens under farm condition.

The present study investigated the performance of the IBD vaccine after experimental inoculation of commercial broiler chickens by evaluating parameters such as clinical signs, gross morphological lesions, bursa-body weight ratios and histopathological lesions including bursal lesion scores.

Deviation from recommended vaccine regimen in vaccination programs involving live vaccines may result in vaccine failures and even disease outbreaks originating from the vaccine strain(s). Manufacturer's instructions were strictly followed in this study. No vaccination related breaks were observed in this study. Maternally derived antibodies (MDA) are detected in the first few days of a chickens life and last for variable periods of time ranging from 7-14 days (Giasuddin et al., 2003). Existing maternal antibodies are important factors in causing inactivation of the vaccine virus resulting vaccination failure (Lukert and Saif, 2003). The experimental flock in the present study, however, was vaccinated on  $D_{11}$ , and boosted on  $\hat{D}_{17}$  without determining the level and sampling was done MDA following

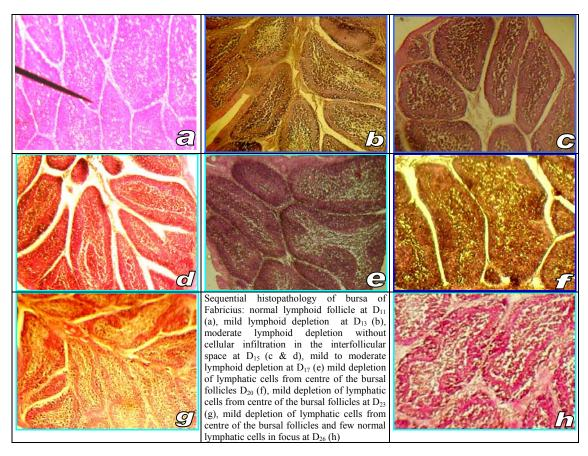

Fig. 1. Histopathological features of the bursa of Fabricius

Table 1.	. Sampling	occasion	at	vaccination
----------	------------	----------	----	-------------

Sampling occasion	Vaccination Status	No. of birds for	Parameters studied			
		Necropsy				
$D_{11}^{*}$	-	3	Clinical signs and			
D <sub>13</sub>	2 (DPV)	3	symptoms Gross morbid			
D <sub>15</sub>	4 (DPV)	3	lesions Bursa-body weight			
D <sub>17</sub> **	6 (DPV)	3	ratios Histopathology			
			Bursa lesion score			
D <sub>20</sub>	3 (DPB)	3	Clinical signs and			
D <sub>23</sub>	6 DPB	3	symptoms Gross morbid			
D <sub>26</sub>	9 DPB	3	lesions Bursa-body weight			
D <sub>23</sub>	-	3	ratios Histopathology			
-			Bursa lesion score			
DPV =Days	post vaccinat	ion, DPB =	Days post boosting,			

DPV =Days post vaccination, DPB = Days post be  $D_{11}^*$  = Primary vaccination,  $D_{17}^{**}$  = Boosting

Table	3.	Statistical	analysis	of	bursal	lesion	scores	of
chicke	ns a	t different s	sampling	occa	sions			

Sampling occasion	No. of sampled birds	Bursal lesion score	Mean±SE
D <sub>11</sub>	3	0,1,1	0.67±0.33
D <sub>13</sub>	3	1,2,1	0.67±0.33
D <sub>15</sub>	3	1,2, 3	$2.00\pm0.58$
D <sub>17</sub>	3	0,1,1	0.67±0.33
$D_{20}$	3	2,1,1	$1.00\pm0.00$
D <sub>23</sub>	3	1,2,1	0.67±0.33
D <sub>26</sub>	3	1,2,1	0.33±0.33
$D_{23}$ *	3	3, 3, 4	3.33±0.33
P Value			0.0003
Level of significance			**

\*\* = Significant (P<0.01), D<sub>23</sub> \* = Affected flock

 
 Table 2. Statistical analysis of bursa-body weight ratios of chickens at different sampling occasions

Statistical analysis	Sampling occasion (Day)							
	<b>D</b> <sub>11</sub>	D <sub>13</sub>	<b>D</b> <sub>15</sub>	<b>D</b> <sub>17</sub>	D <sub>20</sub>	D <sub>23</sub>	D <sub>26</sub>	<b>D</b> <sub>23</sub> *
Mean±SE	2.75	2.71	2.44±	3.39	2.58	2.15	2.41	2.45
	±	±	0.42	±	±	±	±	±
	0.60	0.39		0.13	0.55	0.16	0.28	0.09
P Value	0.0044	0.0256	0.2144	0.0129	0.0051	0.0041	0.0036	0.1024
Level of sig.	**	*	NS	**	**	**	**	NS

 $\overline{D_{23}}^*$  = Affected flock NS = Not Significant (P>0.05), \*\* = Significant (P<0.01) \* = Significant (P<0.05)

primary and booster vaccinations as indicated in Table 1.

(Babiker, et al., 2004).

Gumboro disease is a highly fatal disease where the morbidity rate is close to 100% and the mortality rate is variable but may be up to 80% (Chowdhury, *et al.*, 1996; Hoque, *et al.*, 2001). Nonetheless there was no apparent morbidity recorded in the present study and the mortality rate was zero following vaccination. This finding agrees with that of other researchers

The clinical manifestations of typical Gumboro disease are high fever, off feed, reluctance to move, depression, drowsiness, watery diarrhoea and vent picking (Van den Berg 2000). None of these signs were recorded in the vaccinated flock of the present study as similarly described by many authors (Babiker, *et al.*, 2004). It should be noted that vaccinated flocks may also show different clinical signs characteristic of the disease which will certainly determine vaccination failure caused by a variety of factors (Eterradossi, 2001).

The routine necropsy was done following primary vaccination and boosting as per as experimental design (Table 1). There was no relevant gross morbid lesion recorded during the course of necropsy among the vaccinated birds. Hemorrhages in the skeletal muscles, and junction between the proventriculus and gizzard plus varying degrees of bursal lesions and enteritis are common gross pathological lesions observed in both vaccinated and unvaccinated flocks where vaccination failures or IBD outbreaks (Hoque, *et al.*, 2001)

Bursa-body weight ratio is the vital factor in determining the pathogenicity of the respective IBDV and there is a proportional relationship between bursa - body weight ratio and the pathogenicity of the respective virus (Mazariegos *et al.*, 1990). The bursa-body weight ratios were  $2.75\pm0.60$ ,  $2.71\pm0.39$ ,  $2.44\pm0.42$ ,  $3.39\pm0.13$ ,  $2.58\pm0.55$ ,  $2.15\pm0.16$ ,  $2.41\pm0.28$  and  $2.45\pm0.09$  on D<sub>11</sub>, D<sub>15</sub>, D<sub>17</sub>, D<sub>20</sub>, D<sub>23</sub> and D<sub>26</sub> respectively (Table 2).

The bursa of unprotected/unvaccinated birds with virulent virus histopathologically shows mild to severe lymphoid depletion, follicular atrophy, cystic formation of follicles and bursal hemorrhages (Hoque et al., 2001). The extent of lesions produced in the bursa of fabricius is also proportionally related to the degree of pathogenicity of the infecting virus. In the present study the bursal lesions of the vaccinated flock were histopathologically characterized as either normal follicles, with or without mild to moderate lymphoid depletion, and without follicular atrophy or the development of cystic follicles. There was no indication of follicular regeneration either. However, the histopathological lesions observed in the present study did not imply vaccine failure, as it is normal for such lesions to result from vaccination with live virus, as observed by other workers who previously characterized different bursal lesions produced by other vaccine strains (Raue et al., 2004). Bursal lesion scores were 0.67±0.33, 0.67±0.33, 2.00±0.58, 0.67±0.33, 1.00±0.00,  $0.67\pm0.33$ ,  $0.33\pm0.33$  and  $3.33\pm0$  on  $D_{11}$ ,  $D_{13}$ ,  $D_{15}$ ,  $D_{17}$ ,  $D_{20}$ ,  $D_{23}$ and D<sub>26</sub> respectively, with statistical significance (P<0.01) (Table 3). Relatively minimal lesion scores were observed for all sampling occasions. These results agree with those of other investigators (Raue et al., 2004; Hoque et al., 2001).

This experiment was set, conducted and completed under environmental conditions similar to those under which the vaccine may be applied and vaccination failures are common. However, from the above facts and findings it was concluded that the live freeze-dried Winterfield 2512 G-61 strain used in the vaccine "CEVAC<sup>®</sup> IBD L, ACI, Bangladesh Limited" showed reduced pathogenicity and could potentially prevent IBD outbreaks in healthy flocks without the development of clinical and gross pathological signs.

Nevertheless for the IBDV strain used in the study to be considered as a vaccine candidate, serological evaluation (antibody measurement) and challenge with very virulent strain of IBDV (vvIBDV) following vaccination is a prerequisite.

#### Conclusion

This study revealed that administration of CEVAC<sup>®</sup> IBD L; a live freeze-dried vaccine produced by ACI, Bangladesh Limited from the "Winterfield 2512 G-61 strain" of infectious bursal disease virus was effective for protection against IBDV in chickens and the vaccine virus showed the reduced level of pathogenicity in broiler chickens. No detectable gross lesions were found during necropsy and bursa-body weight ratios determinations. Histopathological lesions were characterized as varying degrees of lymphoid depletion, and the bursal lesions scores. No outbreaks were noted in the vaccinated flock.

# Acknowledgment

The authors would like to thank Dr. Md. Zalal Uddin Sarder, Associate Professor, Department of Animal Husbandry and Veterinary Sciences, Rajshahi University, Rajshahi, Bangladesh, for his valuable suggestions, constructive critisms and judicious comments during MS Thesis evaluation.

# References

- Abdel-Alim GA and YM Saif, 2001. Immunogenicity and antigenicity of very virulent strains of infectious bursal disease viruses. Avian Dis. 45: 92-101.
- Babiker MAA, IE Yahia, K Noura and ME Manal, 2004. Evaluation of four commercial anti Infectious Bursal Disease (IBD) vaccines under Sudan Conditions. Int J Poult Sci, 7: 570-573.
- Chowdhury EH, MR Islam, PM Das, ML Dewan and MSR Khan 1996. Acute infectious bursal disease in chickens: pathological observation and virus isolation. Asi-Aus J Anim Sci, 9:465-469.
- Eterradossi N 2001. Major advances in infectious bursal disease virus (IBDV) research since the first international IBDV/CIAV symposium (Rauischholzhausen, Germany. Proc on II. International Symposium on "Infectious Bursal Disease and Chicken Infectious Anaemia" Rauischholzhausen, Germany, July 16-20, 2001, pp: 6-23.
- Faragher JT, WH Allan and PJ Wyeth 1974. Immunosuppressive effects of infectious bursal agent on vaccination against Newcastle disease. Vet Rec, 95:385-388.
- Giasuddin M, J Alam, MR Islam and MM Rahman 2003. Epidemiological investigation of infectious bursal disease in Bangladesh. Proc on 3rd International Poultry Show and Seminar. Dhaka, Bangladesh, February 28 - March 2, 2003. pp: 99-103.
- Hirai K, K Kunhiro and S Shimakura, 1979. Characterization of immunosuppression in chickens by infectious bursal disease virus. Avian dis, 24: 950 -965
- Hoque MM, A R Omar, LK Chong, M Hair-Bejo and I Aini 2001. Pathogenicity of Sspl-positive infectious bursal disease virus and molecular characterization of the hypervariable region. Avian Pathol, 30:369-380.
- Lukert PD and YM Saif 2003. Infectious Bursal Disease. In: Diseases of Poultry, (11th ed.). Iowa State Press, Ames, Iowa. pp: 161-179.
- Luna LG 1968. Manual of Histopathologic Staining Methods of the Armed Forces Institute of Animals (3<sup>rd</sup> ed.). McGraw-Hill Book Company, London.
- Raue R, MR Islam, MN Islam, KM Islam, SC Badhy, PM Das, and H Muller, 2004. Reversion of molecularly engineered, partially attenuated, very virulent infectious bursal disease virus during infection of commercial chickens. Avian pathol, 33 (2): 181-189.
- Tanimura N, K Tsumakoto, K Nakamura, M Narita and M Maeda, 1995. Association between pathogenicity of infectious bursal disease virus and viral antigen distribution detected by immunohistochemisty. Avian Dis, 39:9-20.
- Van den Berg TP 2000. Acute infectious bursal disease in poultry: a review. Avian Pathol, 29:175-195.
- Yamaguchi, T Knodo, T Inoshima, Y Ogawa, M Miyoshi, M Yanai, T Masegi, TH Sukhahi. and K Hirai 1996. *In vitro* attenuation of highly virulent infectious bursal disease virus: some characteristics of attenuated strains. Avian Dis, 49: 501-509.